

Nome: R.E.R.M.G.F
Idade: 77 anos
Preceptor: Dr. Carlos Abath

História Clínica:

Paciente com história de cianose de 1-3º pododáctilo esquerdo associado a frialdade de antepé de início há 1 semana com piora progressiva

Comorbidades:

- HAS
- DM-2
- Ex-tabagista
- Coronariopata
- Passado de diversas angioplastias coronarianas e de membros

Fe	Po	Tp	Ta
1+	0	0	0

Exames:

- AngioRNM de pelve e membros (07/03/2025)

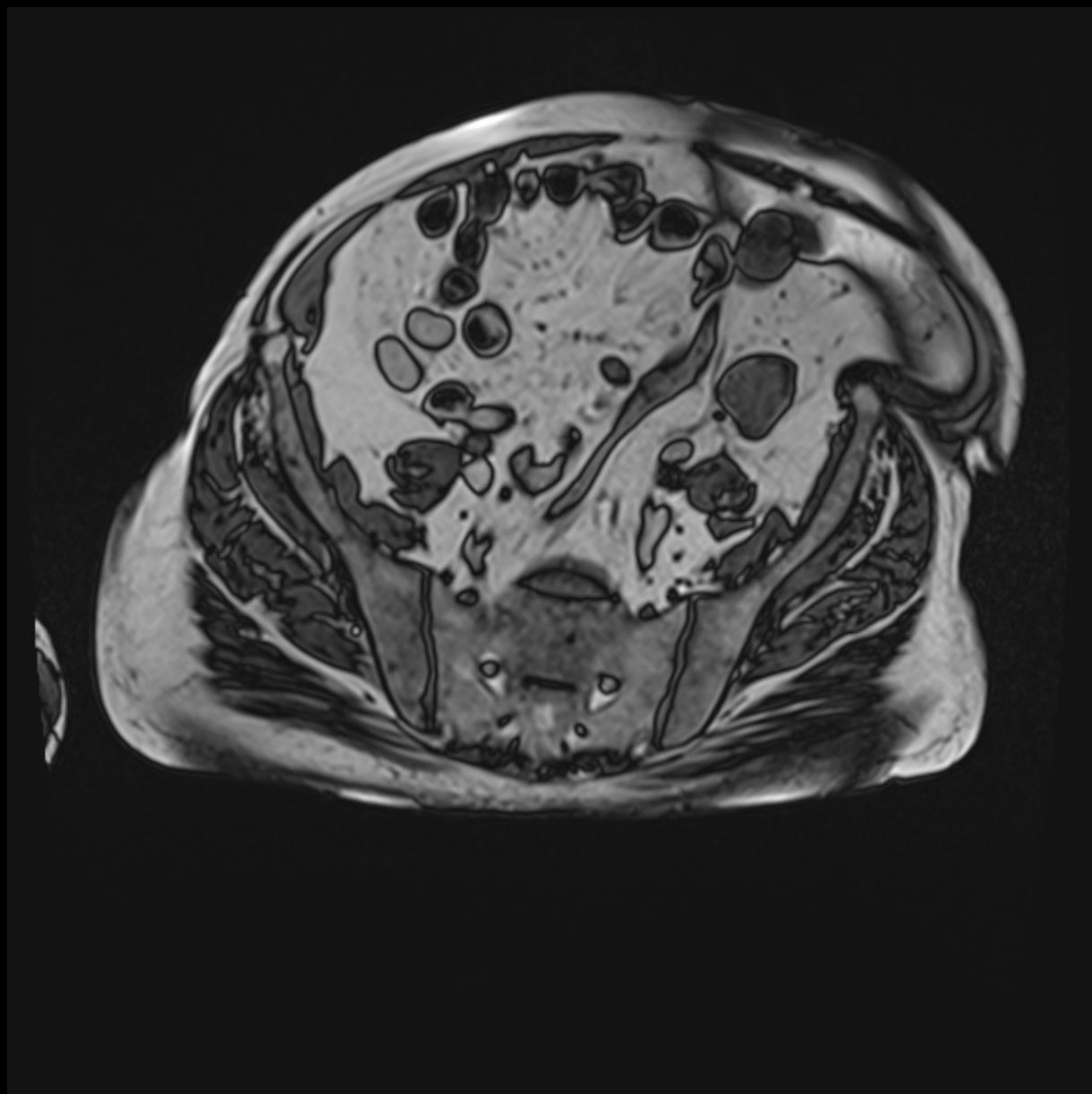

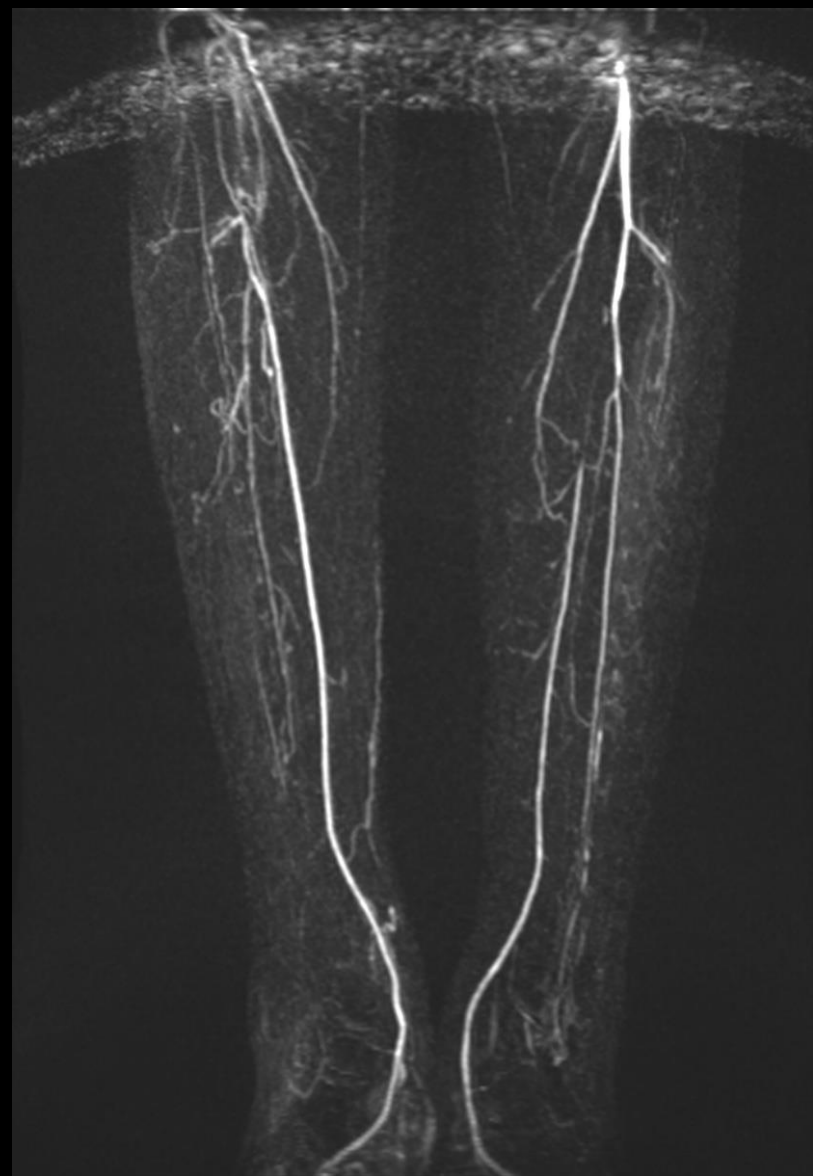

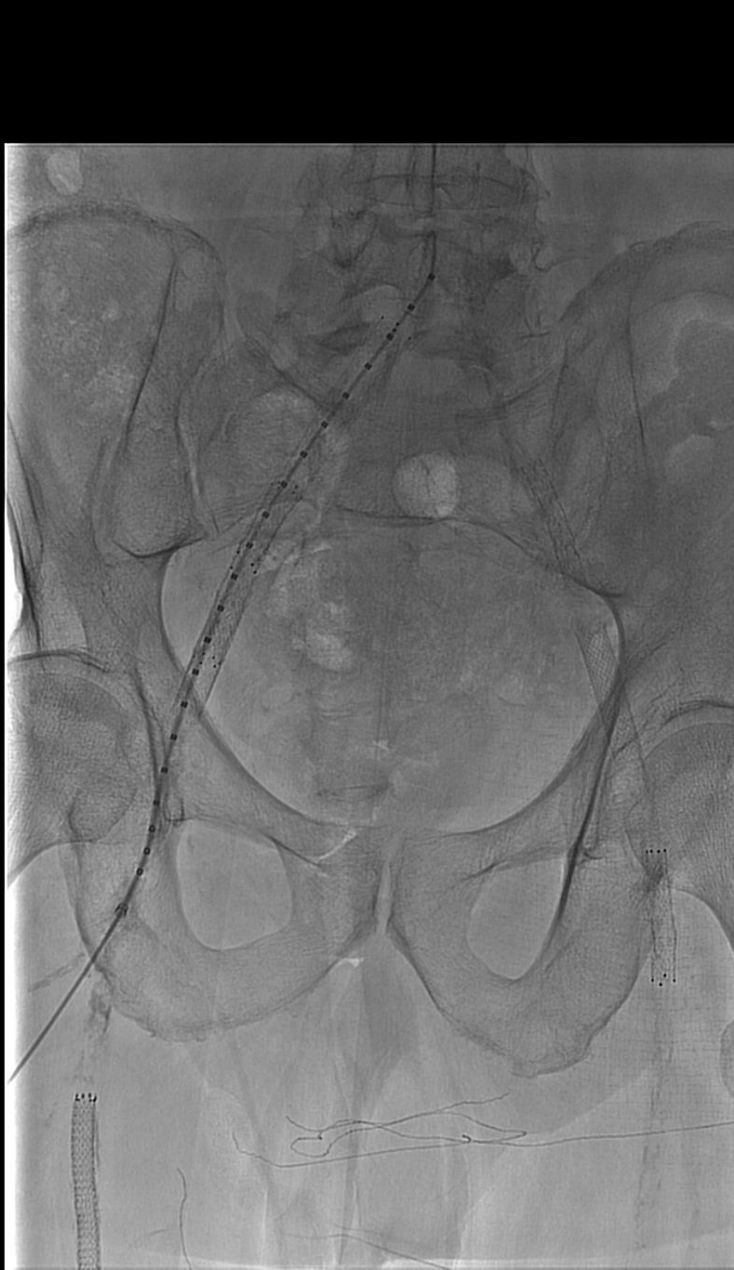

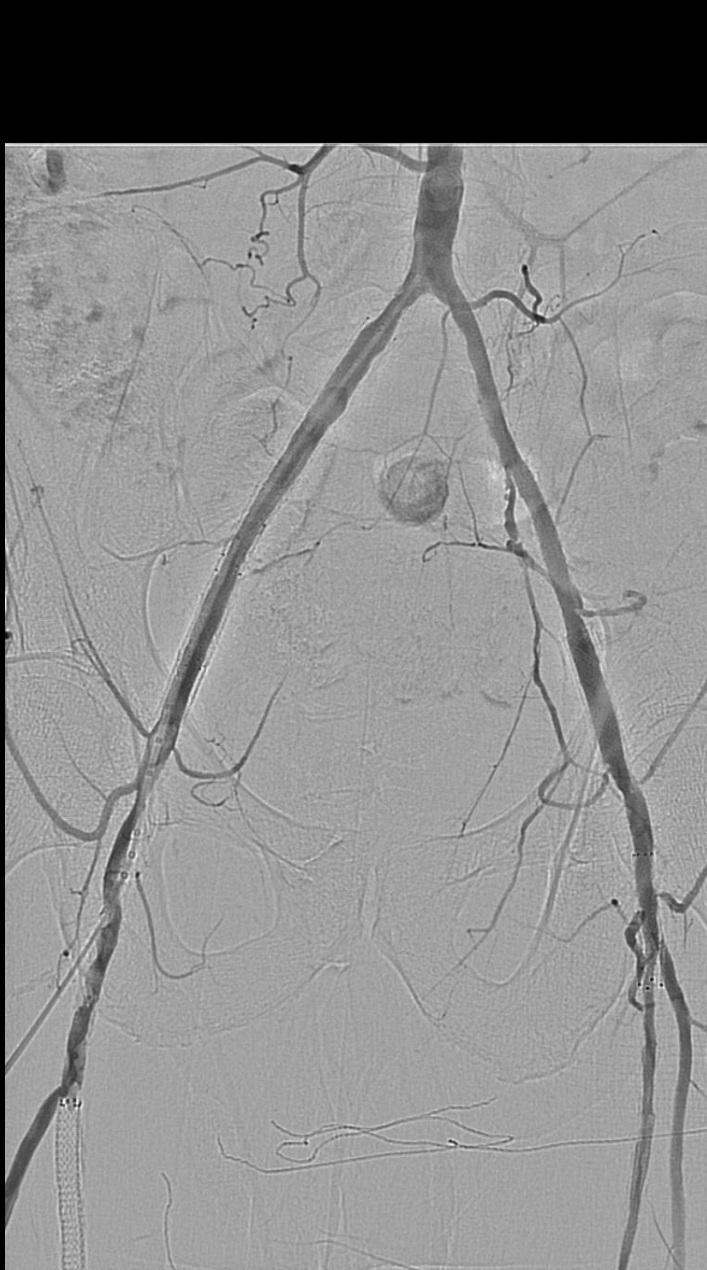

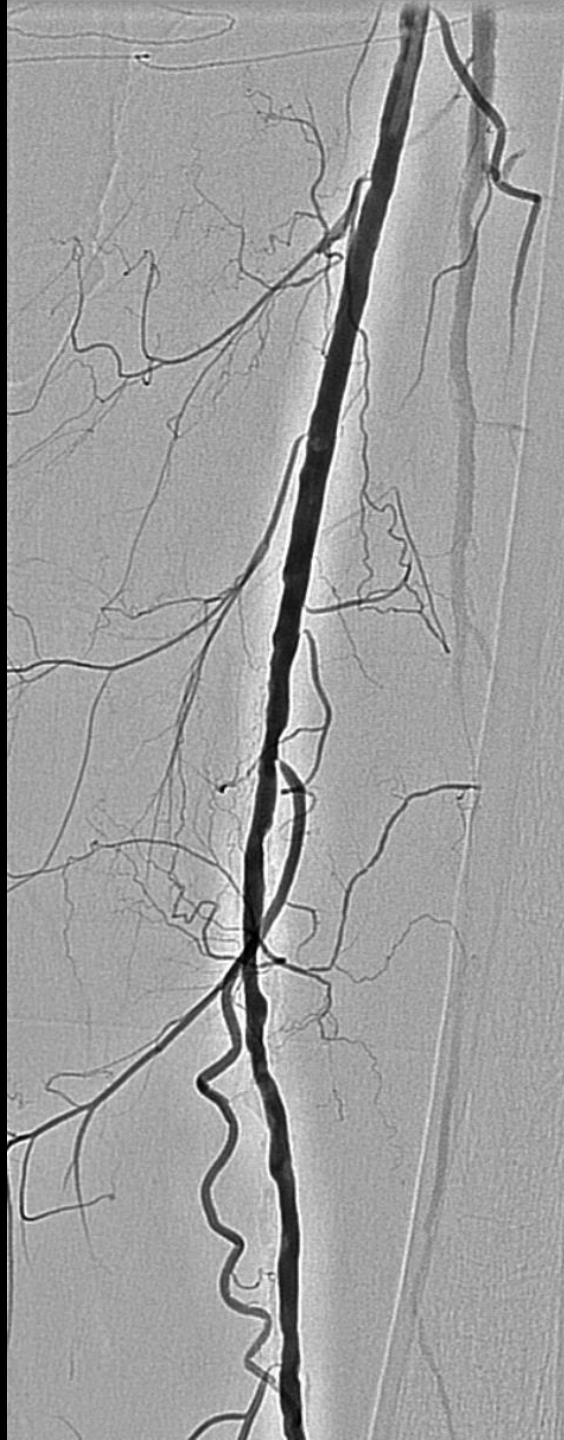

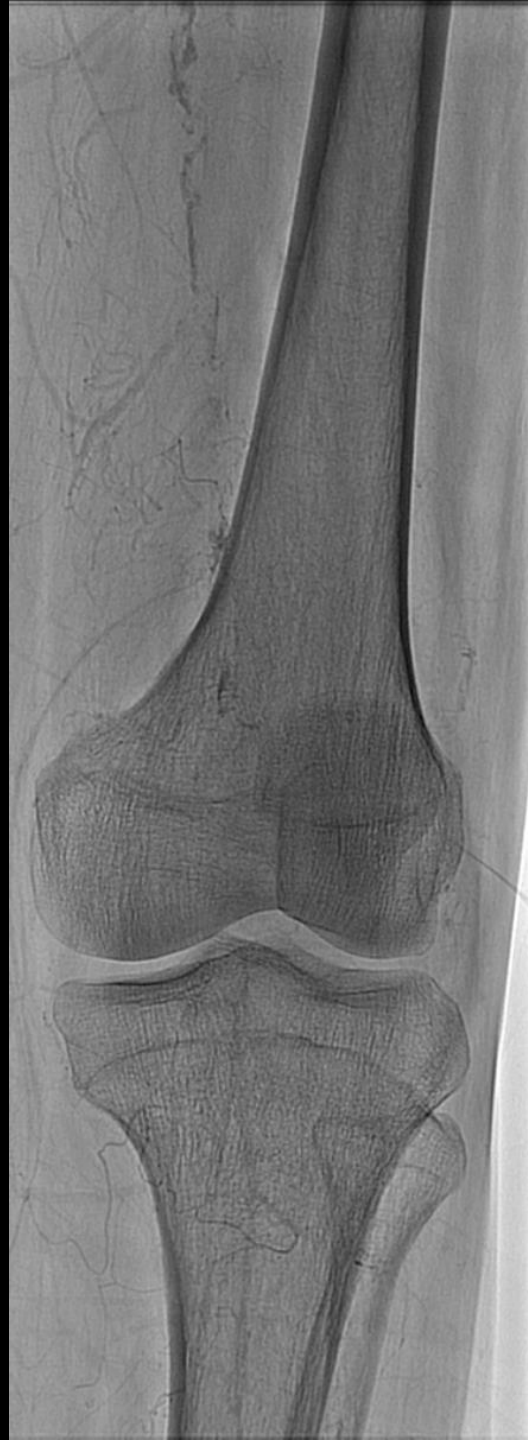

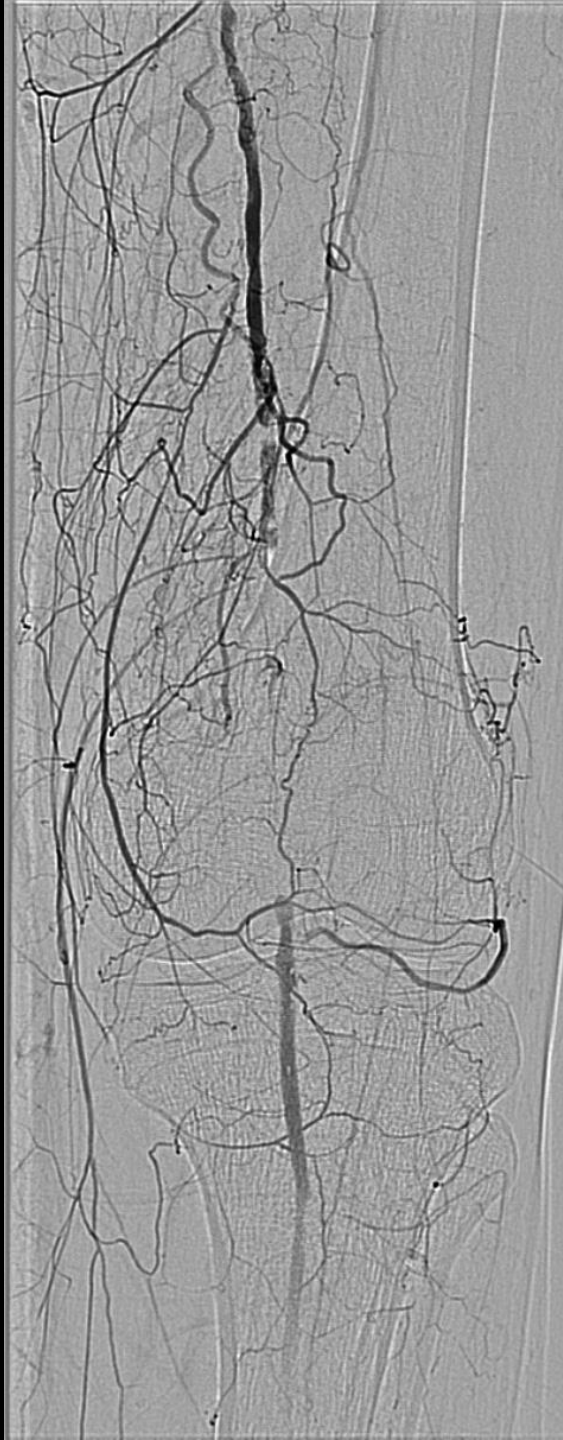

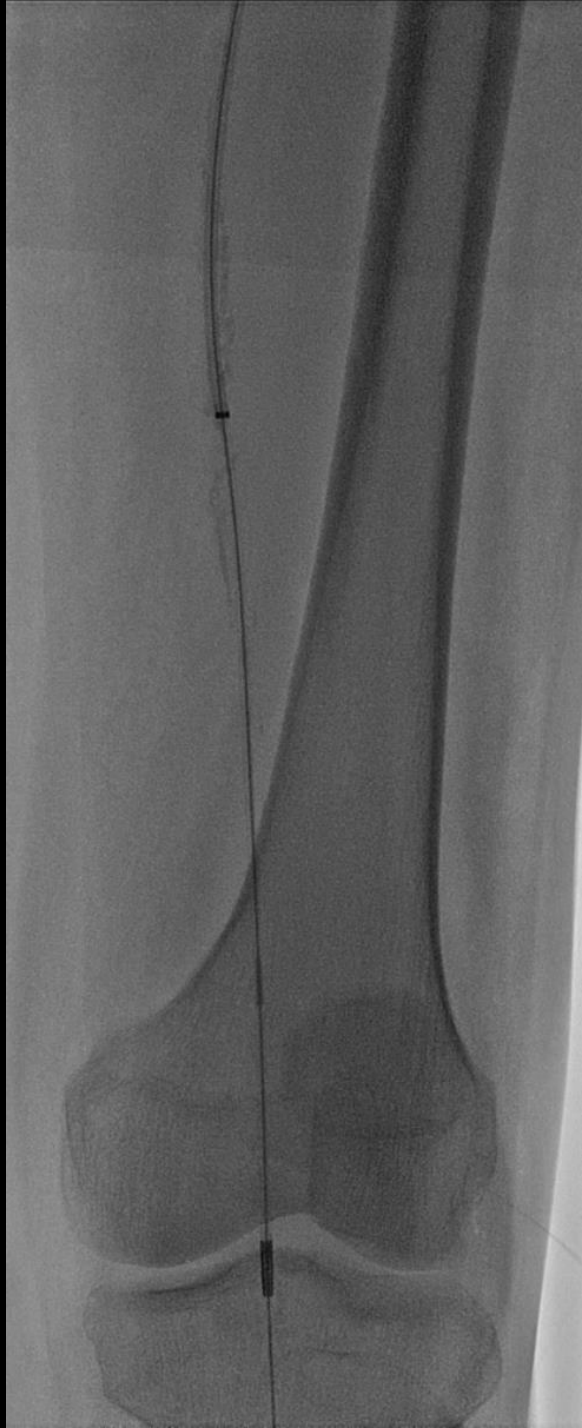

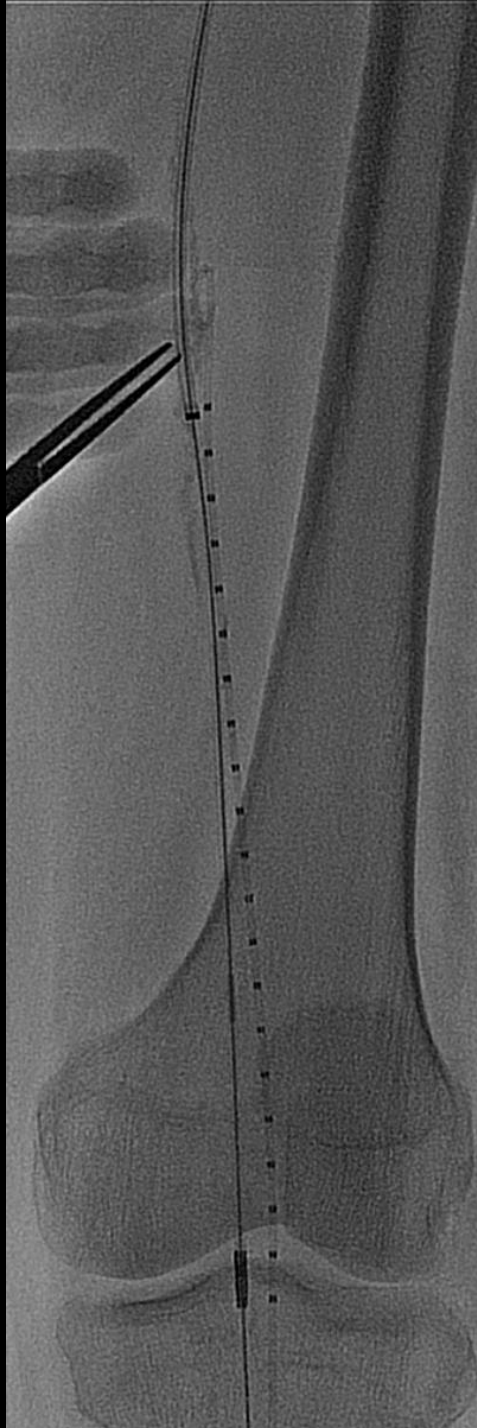

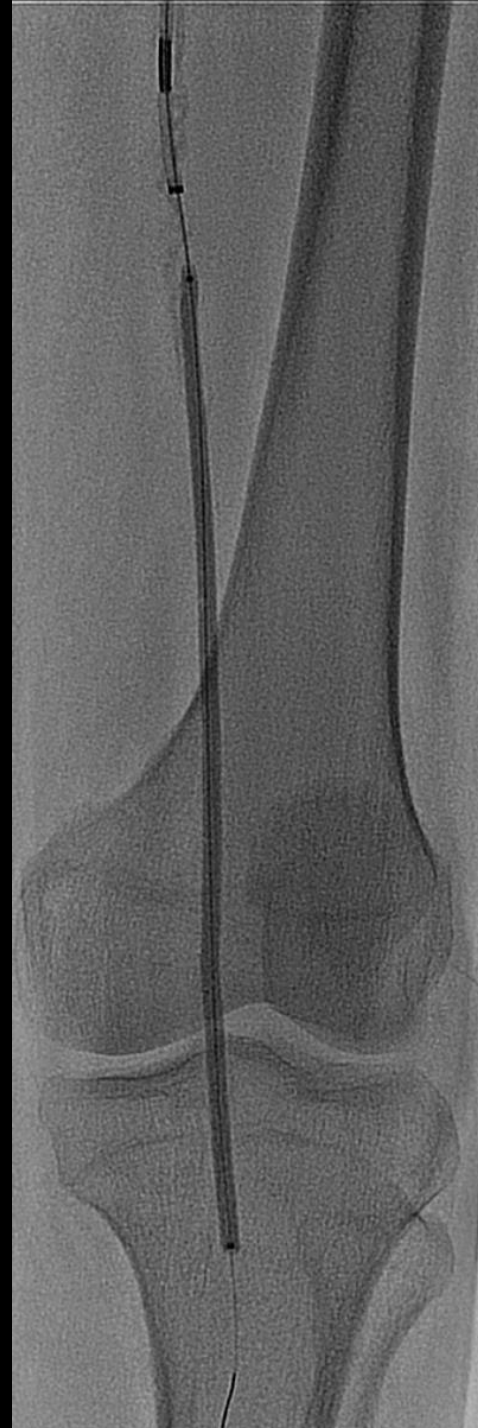

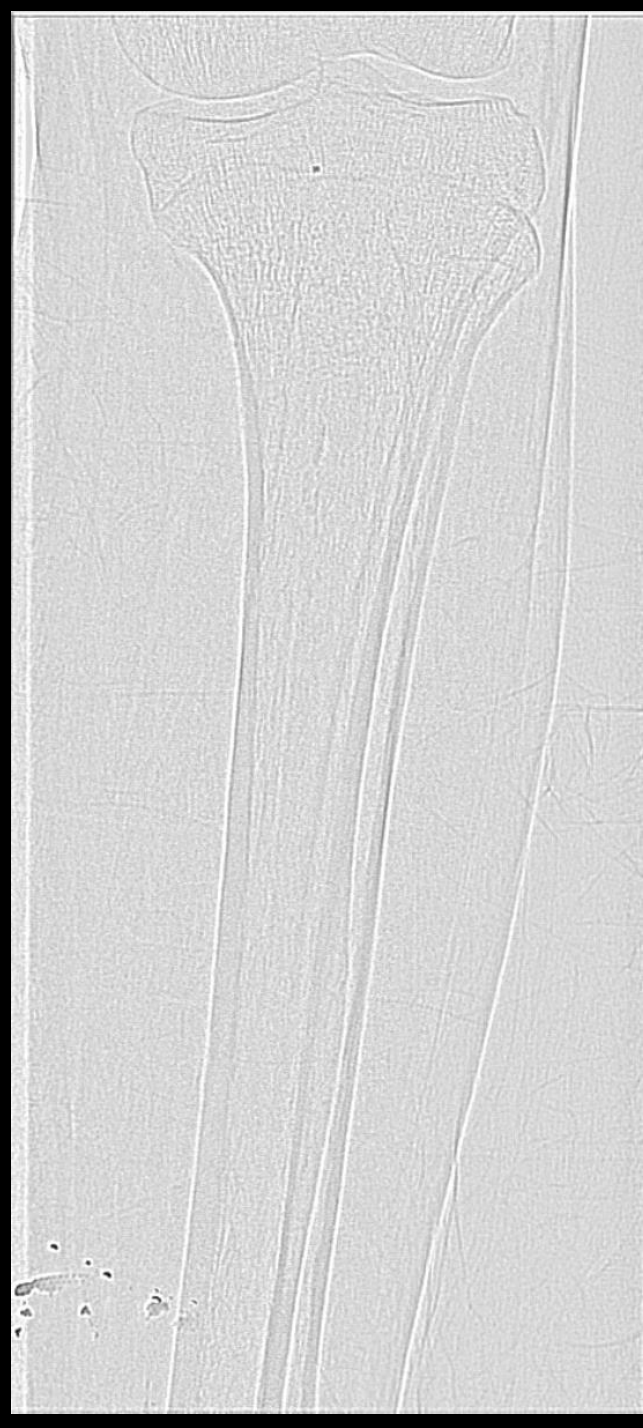

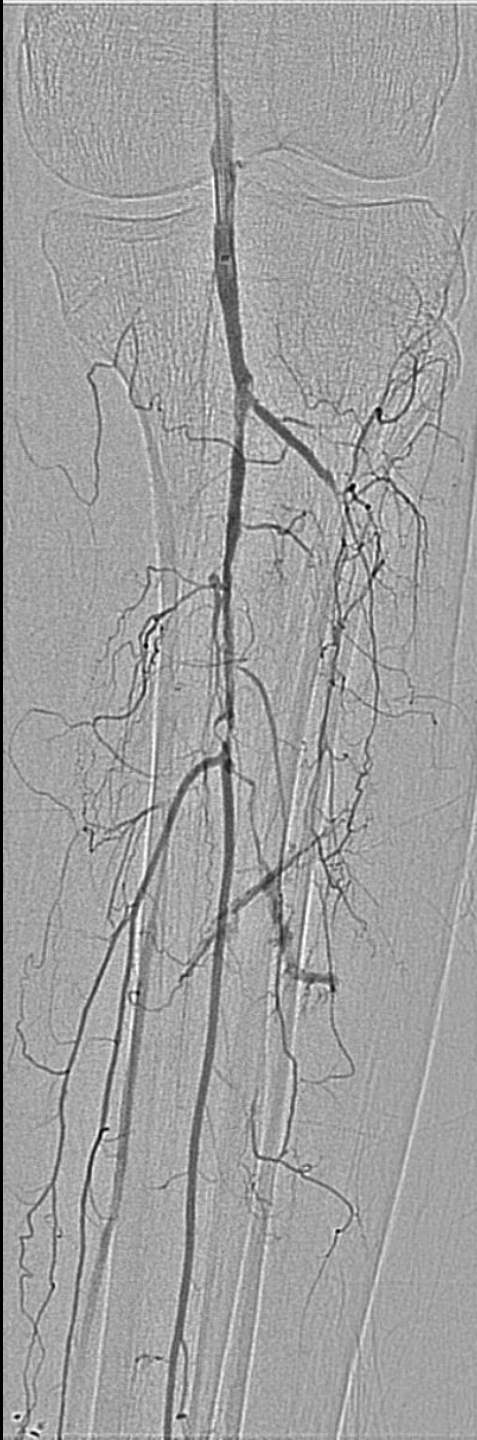

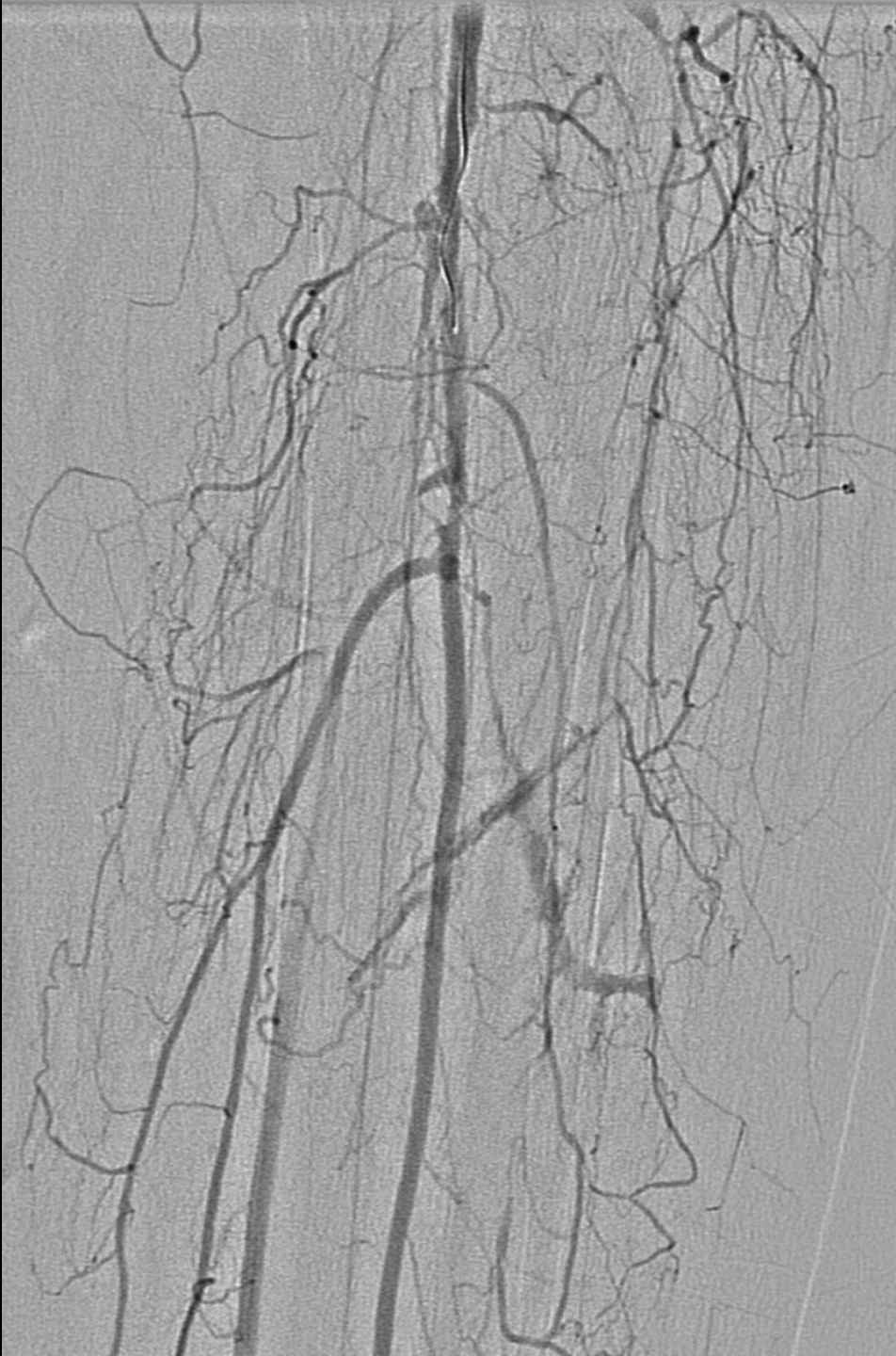

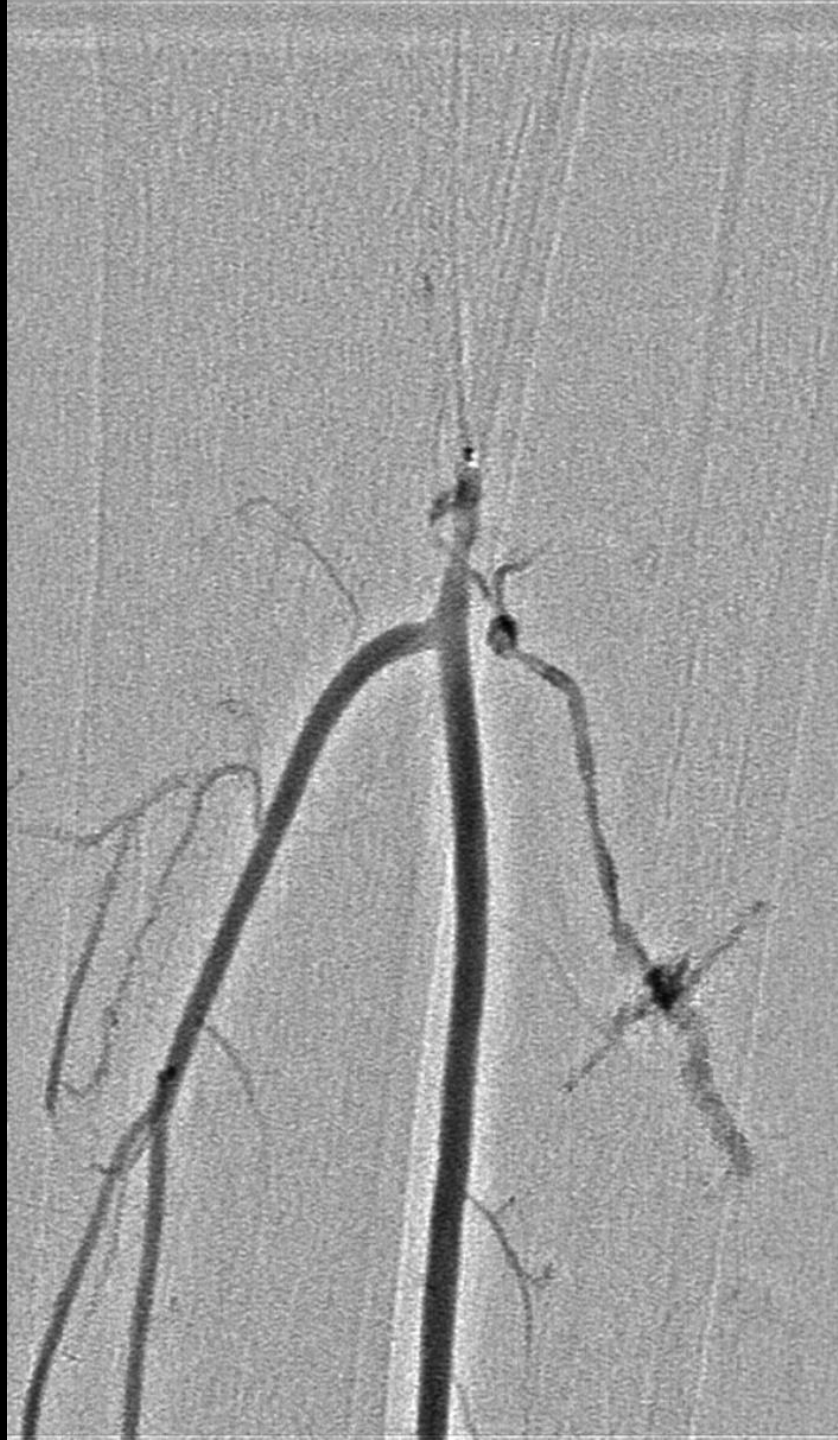

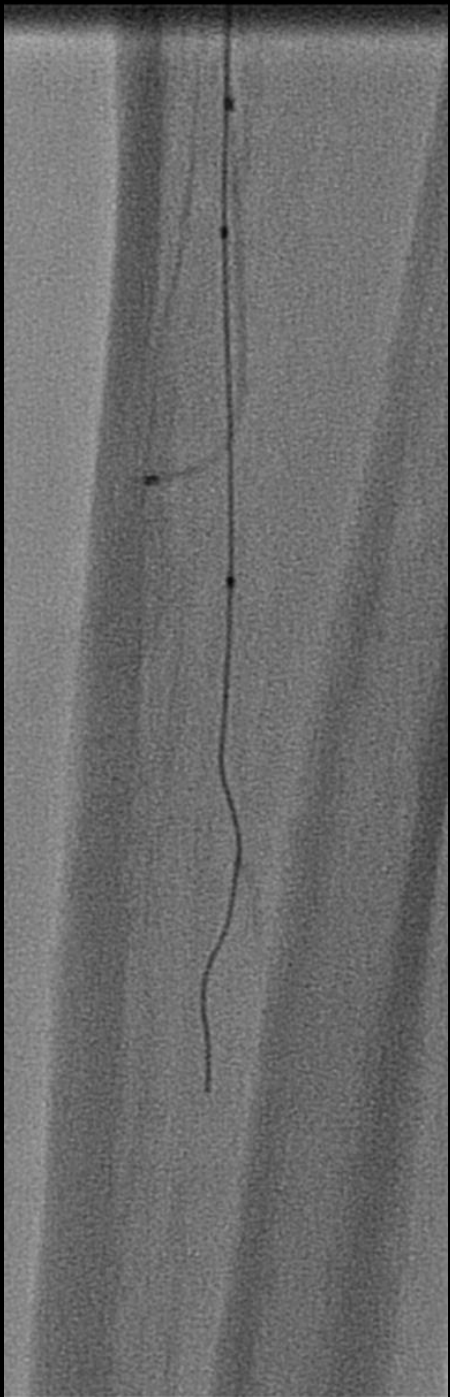

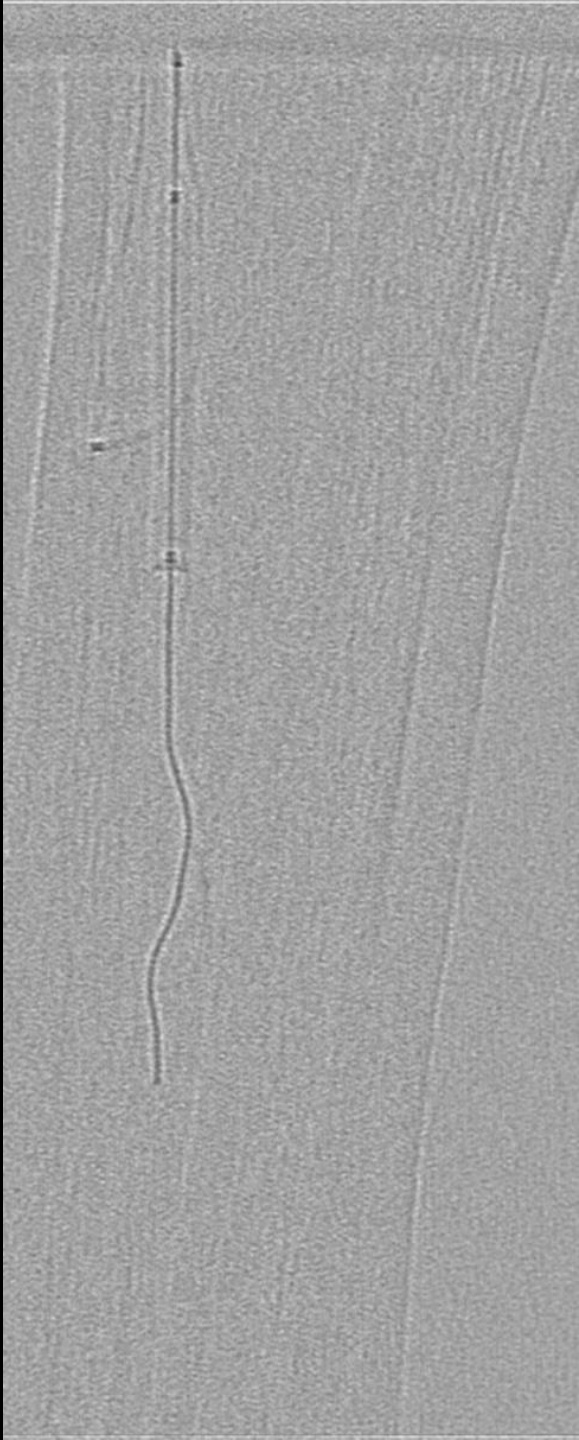

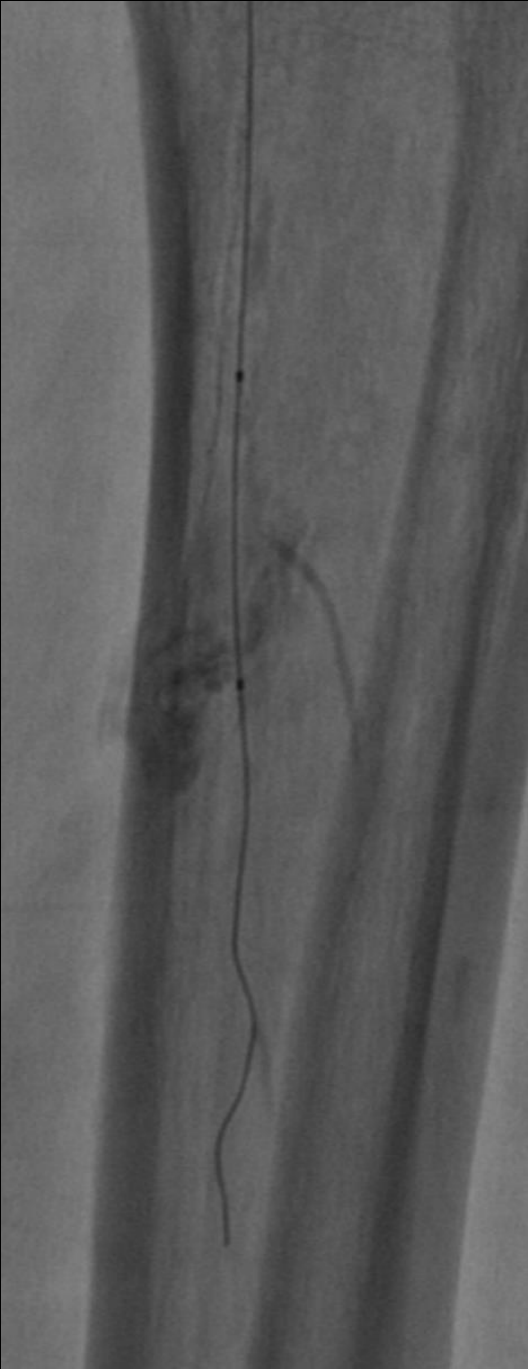

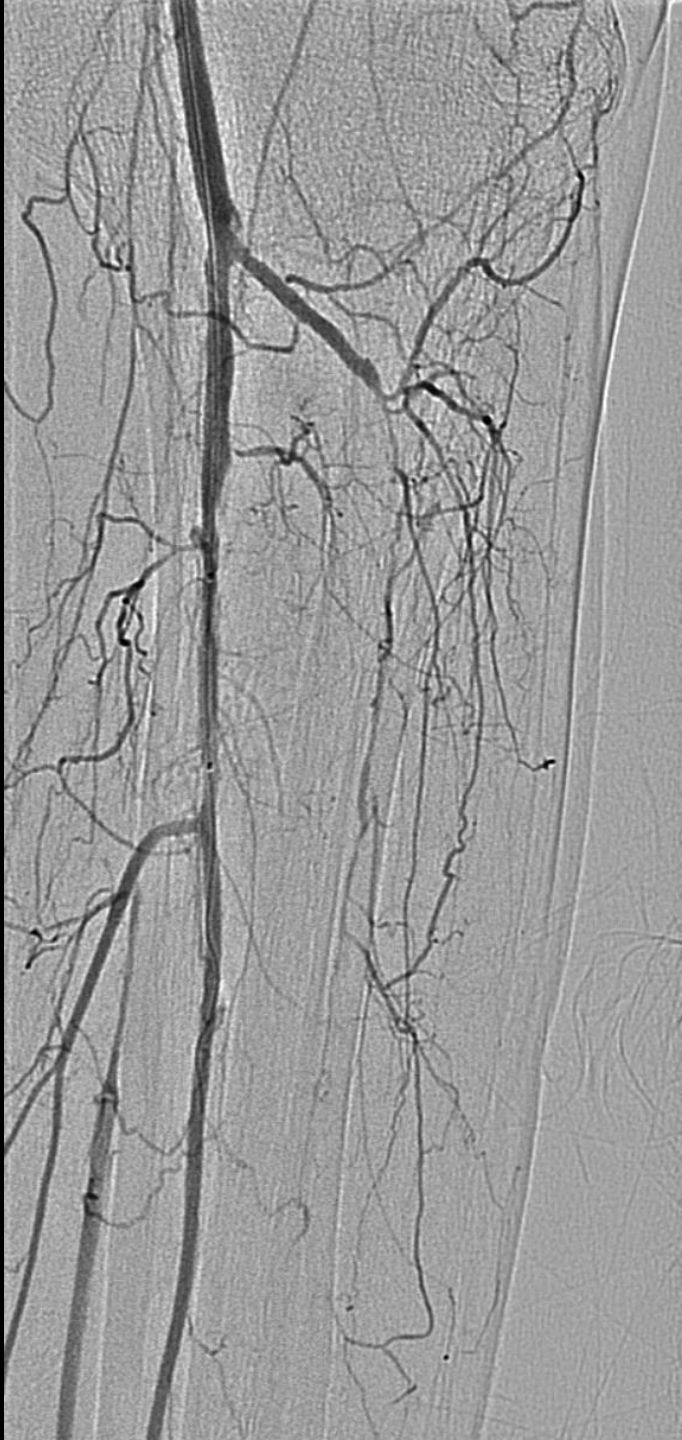

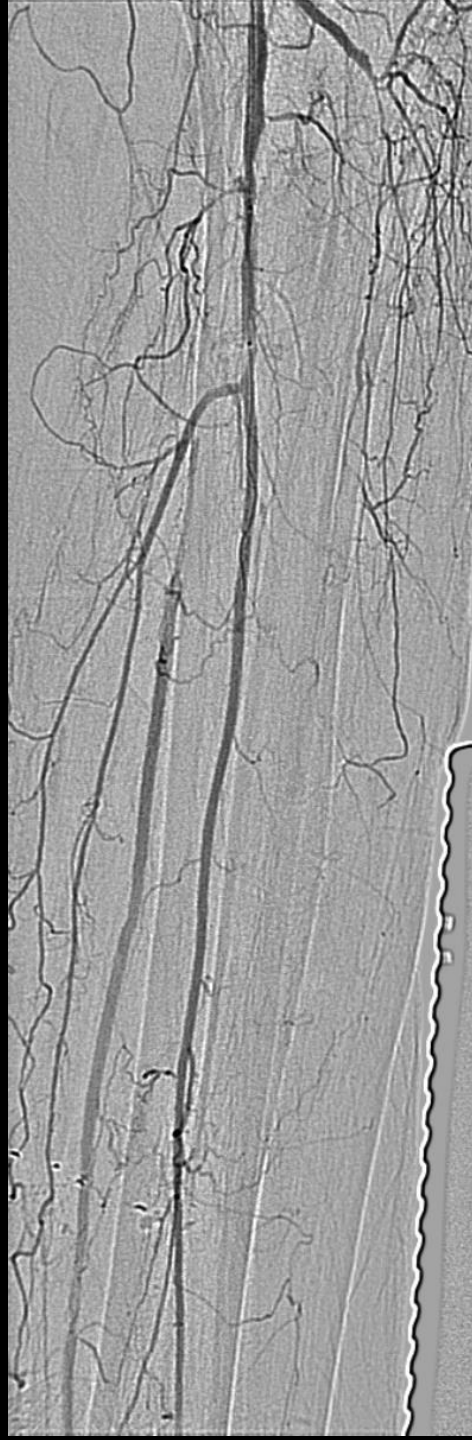

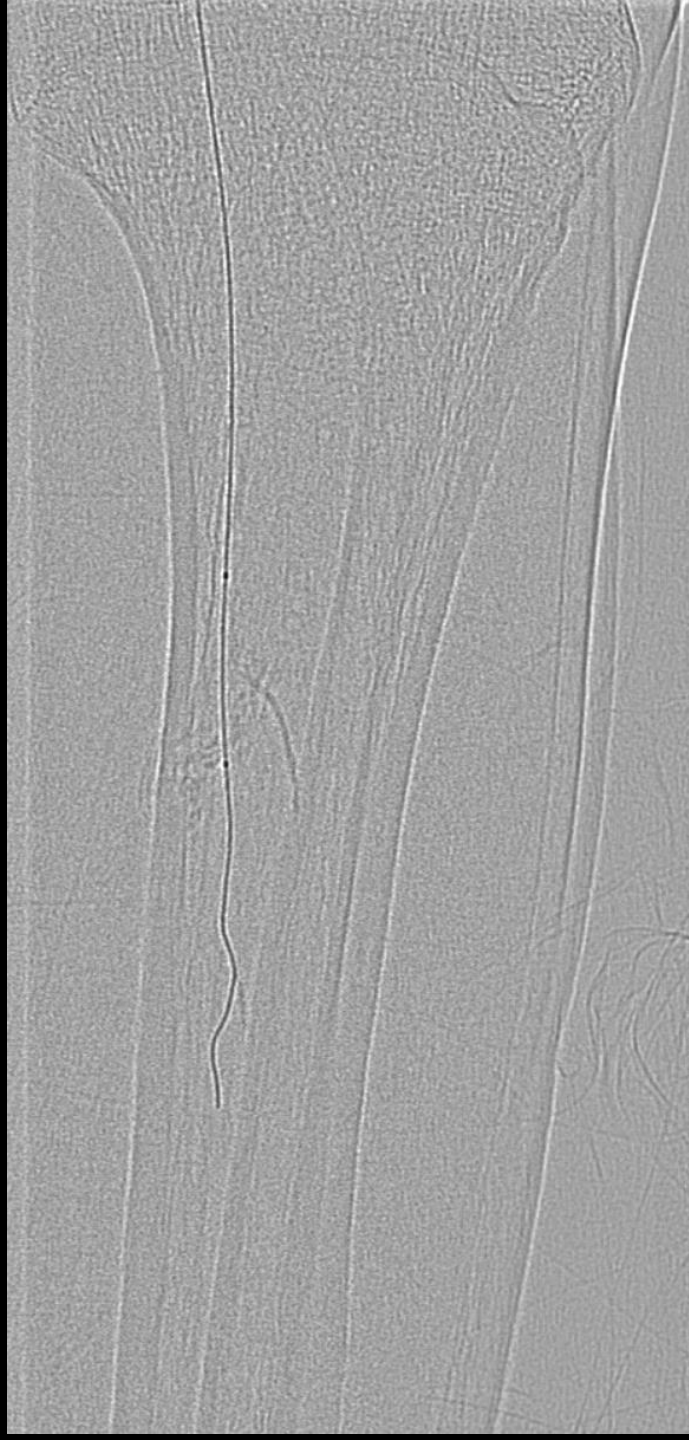

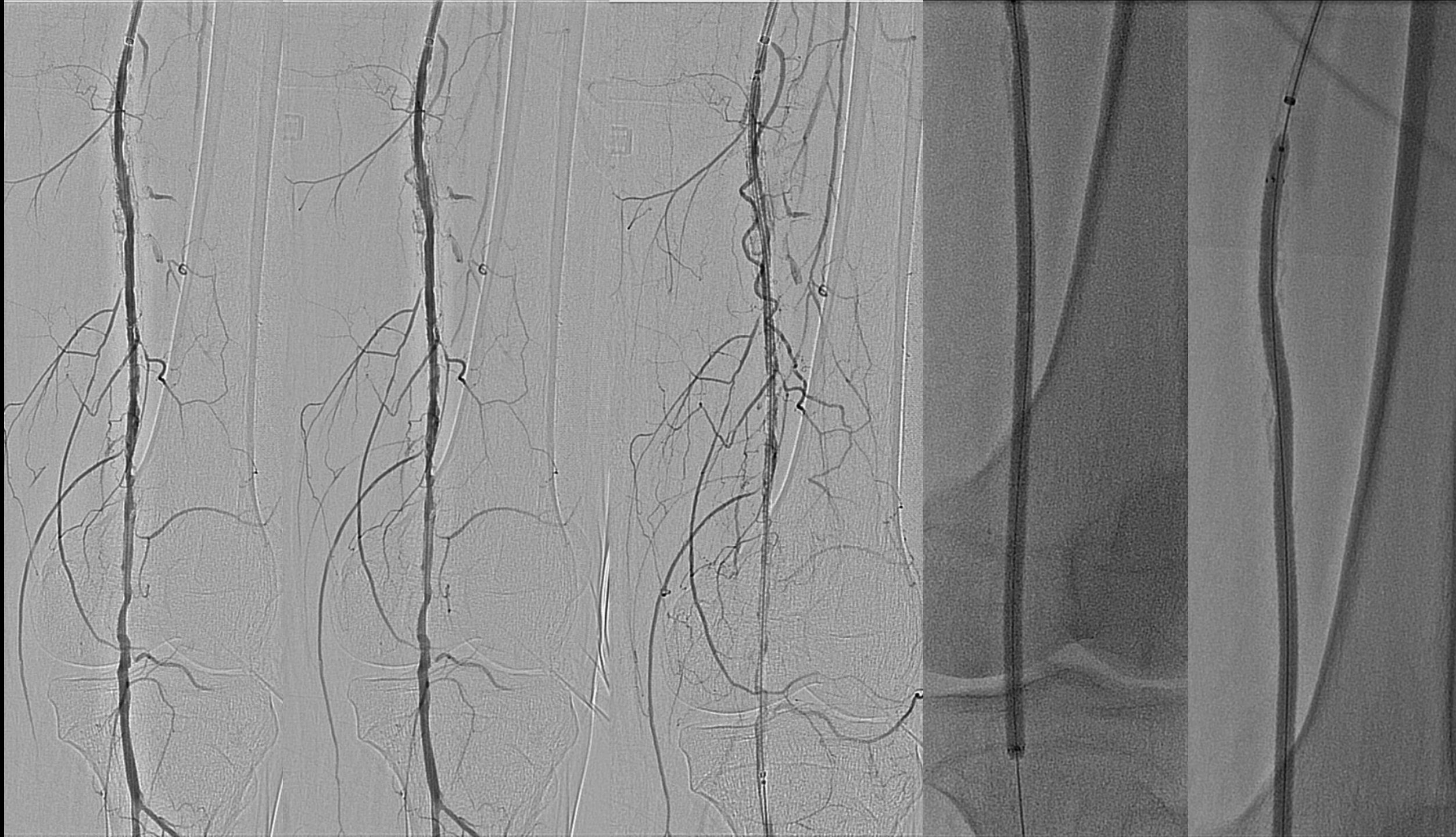

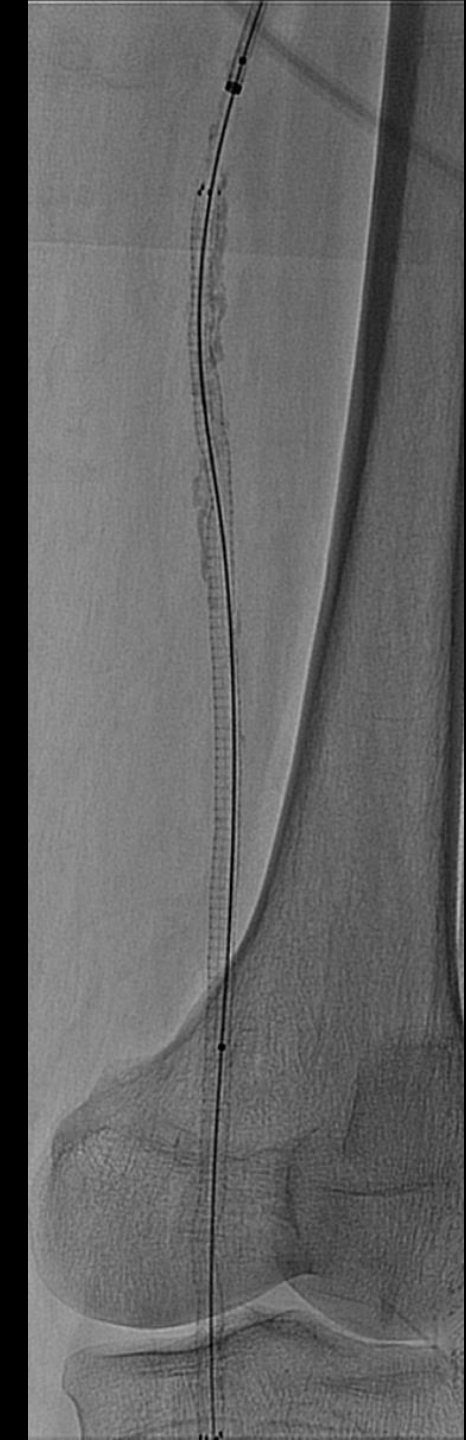

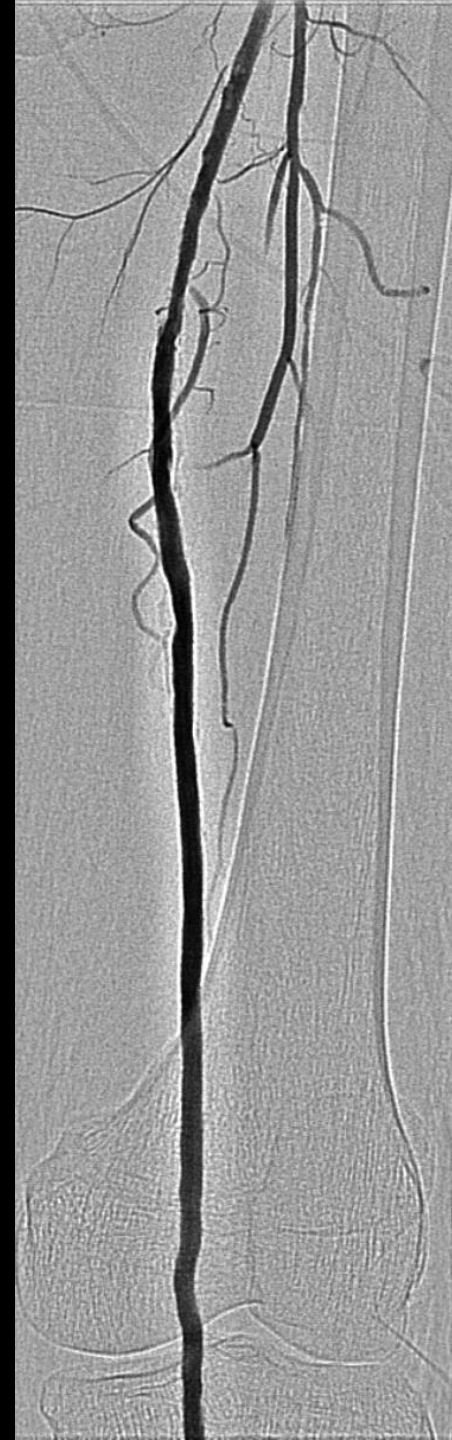

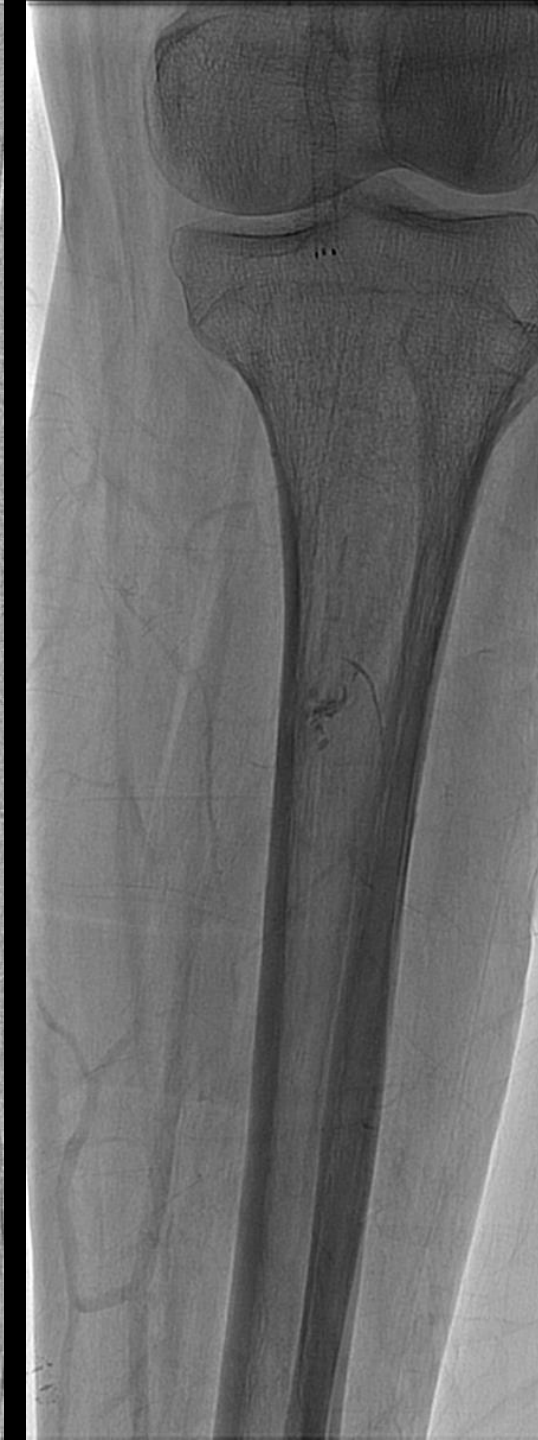

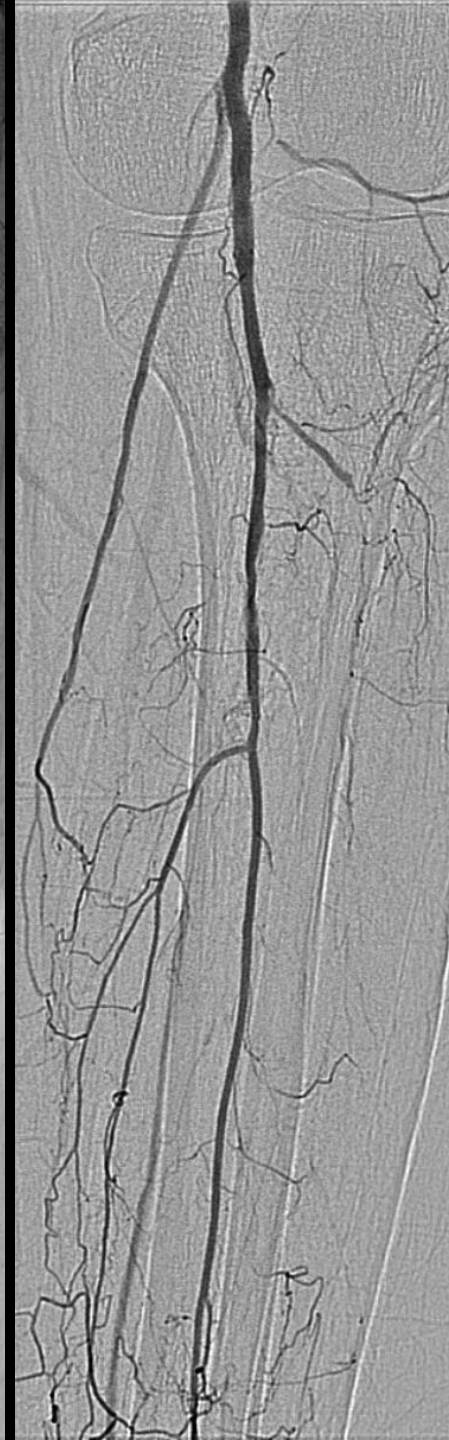

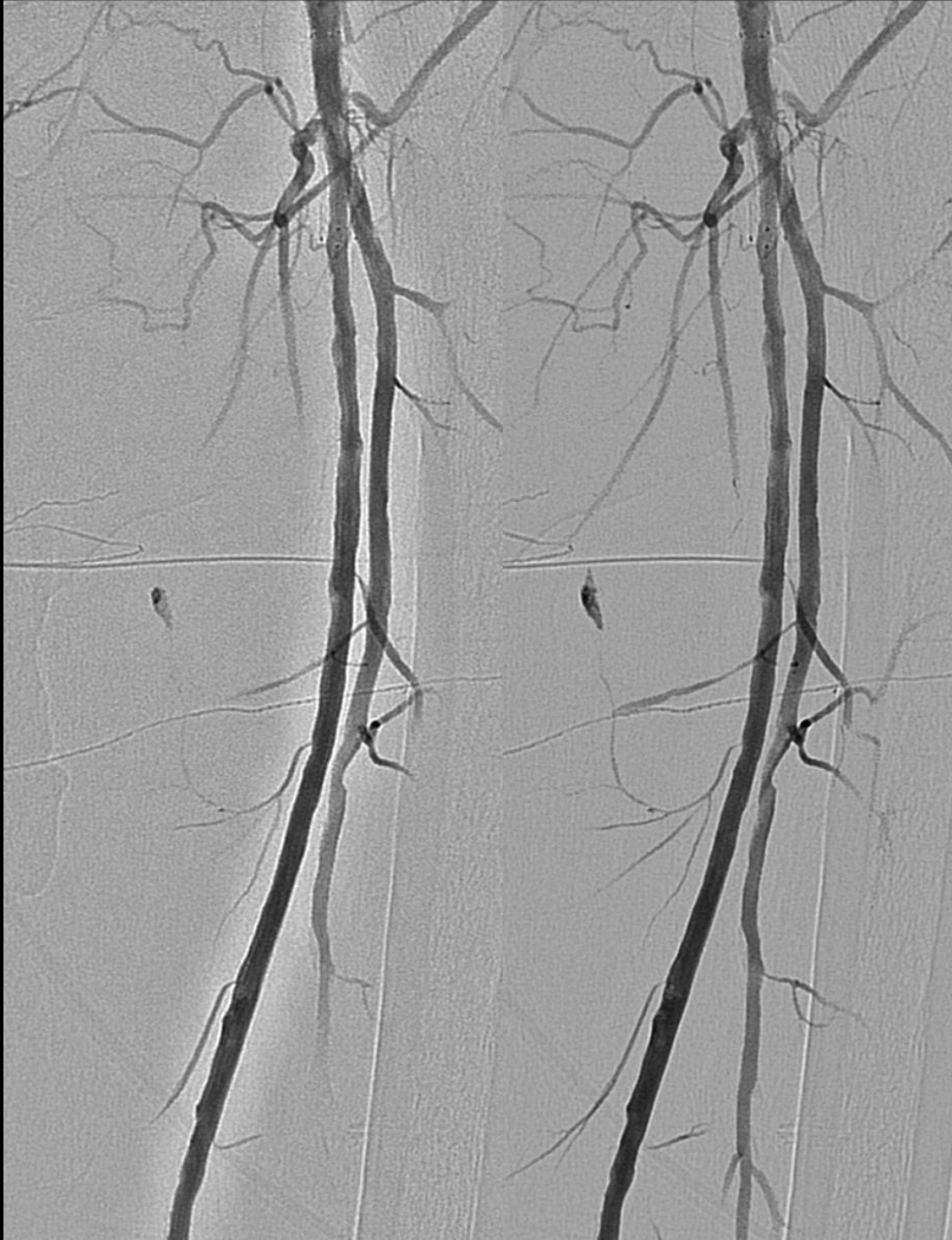

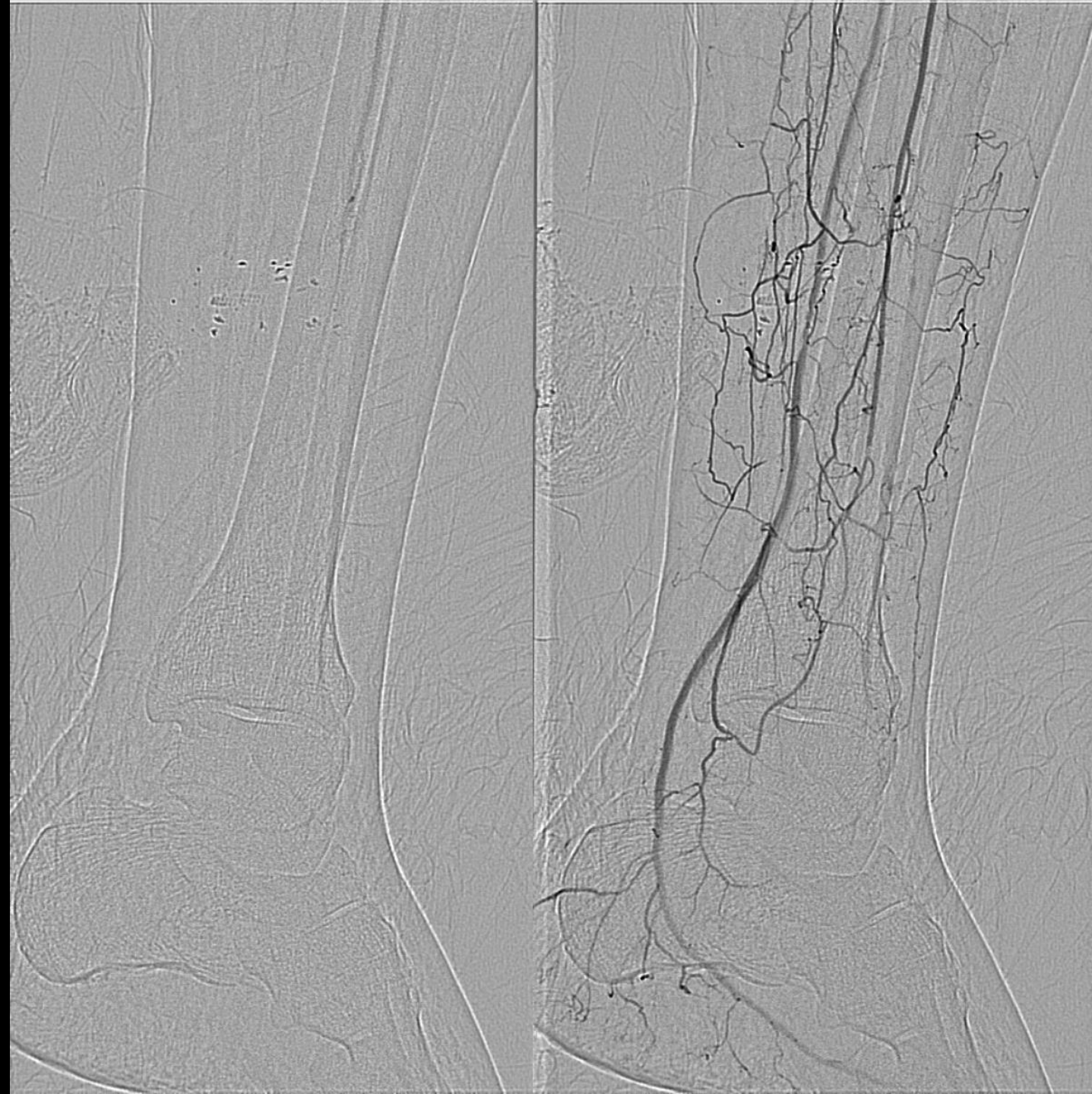

ANGIORAD

RADIOLOGIA VASCULAR E INTERVENCIÓNISTA
NEURORADIOLOGIA TERAPÉUTICA

Procedimento Realizado:

- MIE - ATP de FeSup distal + Pop com implante de Stent recoberto Viabahn



ANGIORAD

RADIOLOGIA VASCULAR E INTERVENCIÓNISTA
NEURORADIOLOGIA TERAPÉUTICA

Evolução clínica:

- Melhora da dor e perfusão de MIE
- Sem intercorrências
- Alta hospitalar em 1º DPO



MATERIAIS:

INTRODUTOR	Introdutor 5Fr x 10cm Bainha trífurca 5Fr x 90cm/CXI 4Fr x 90cm Bainha Ansel Modificada 7Fr x 45cm
FIO GUIA	Fio guia Hidrofílico 0,035" x 260cm Microguia Synchro Select 0,014" x 215cm
CATETER	Pigtail Centimetrado Microcateter Echelon-10
ESPECIAL	BA Oceanus 4x200mm BA Oceanus 5x200mm Viabahn 5x250mm Histoacryl + Lipiodol BA Euphonia 3x25mm