

Nome: A.C.T.M
Idade: 71 Anos
Data: 25/07/2025
Dr Marco Rivera

COMORBIDADES:

- Hipertensão essencial
- DM 2
- Ansiedade

HDA:

- Paciente com história de TVP Ilíaco-femoral esquerda mar/24 sendo anticoagulada com Rivaroxabana e realizado investigação terapêutica.

AngioTC: 17/12/24



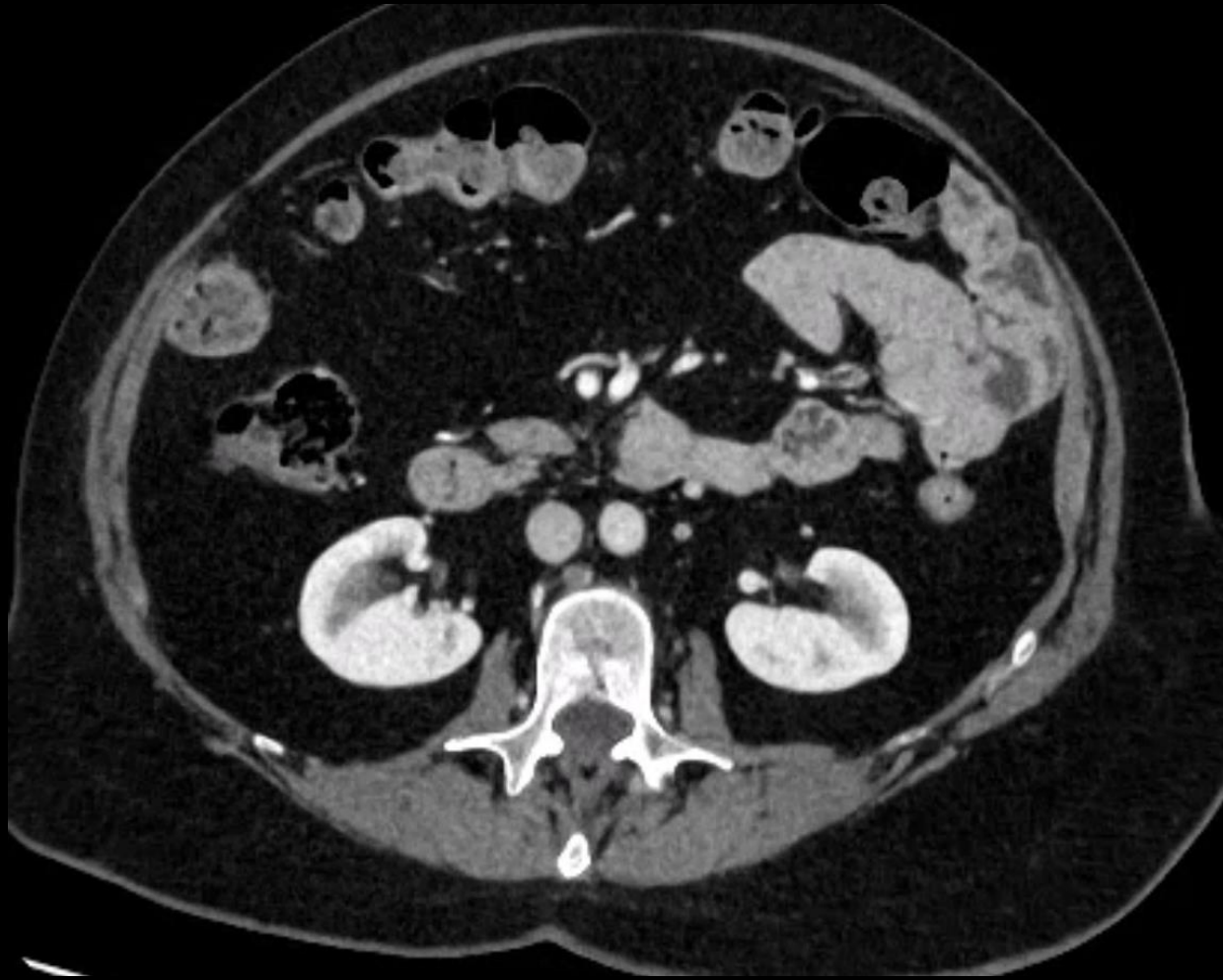

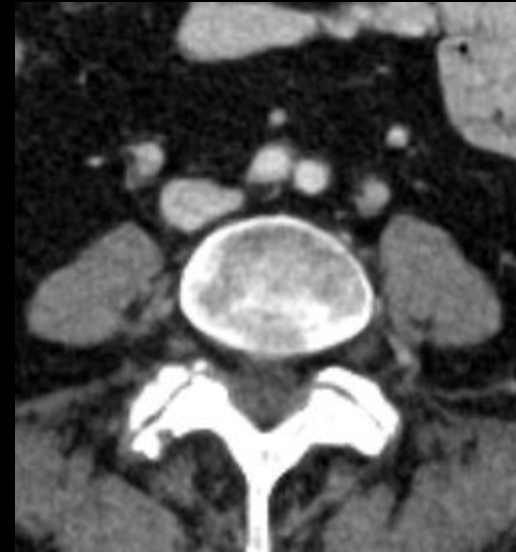

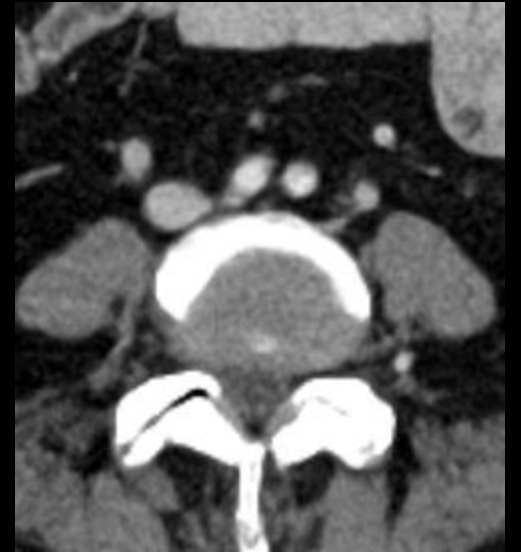

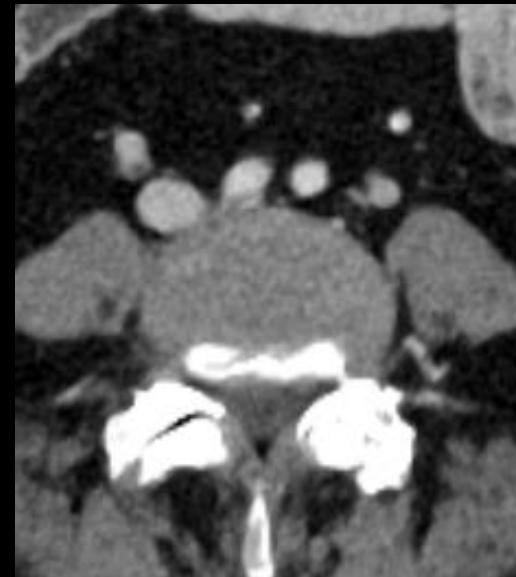

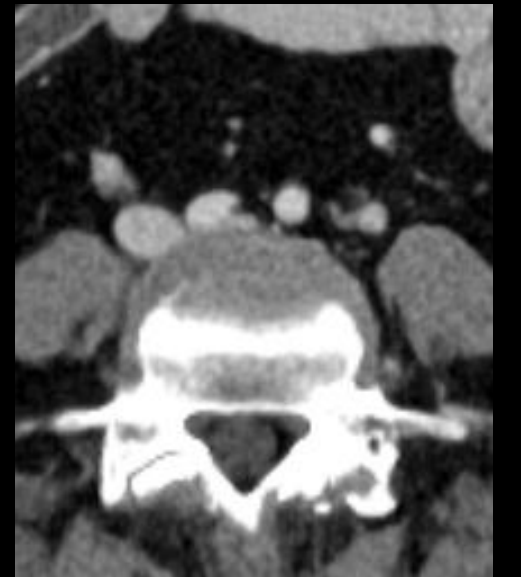

AngioTC: 17/12/24



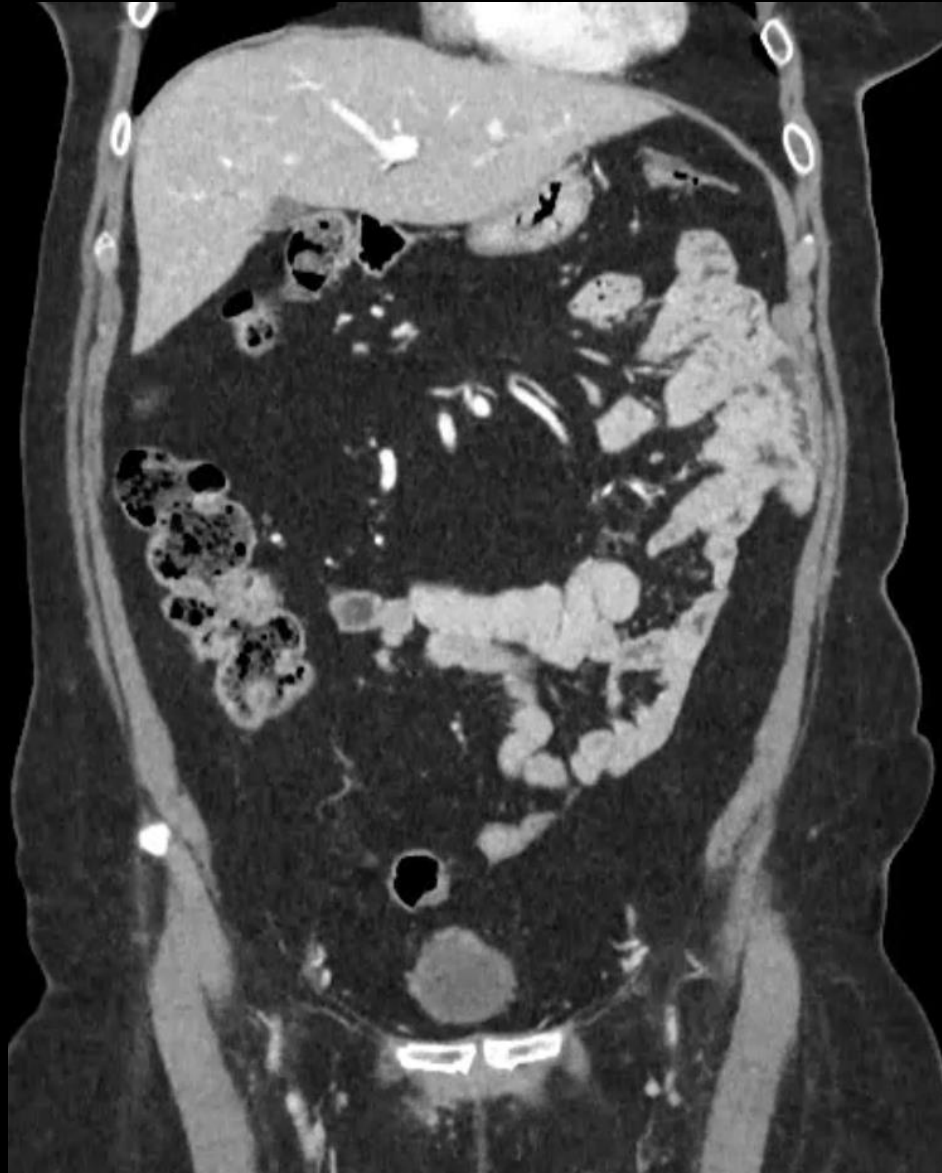

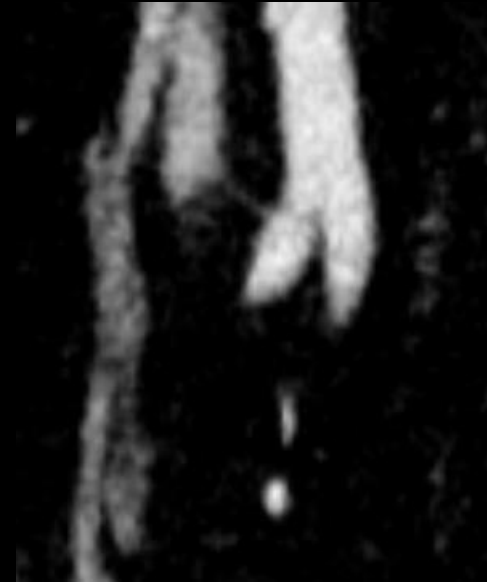

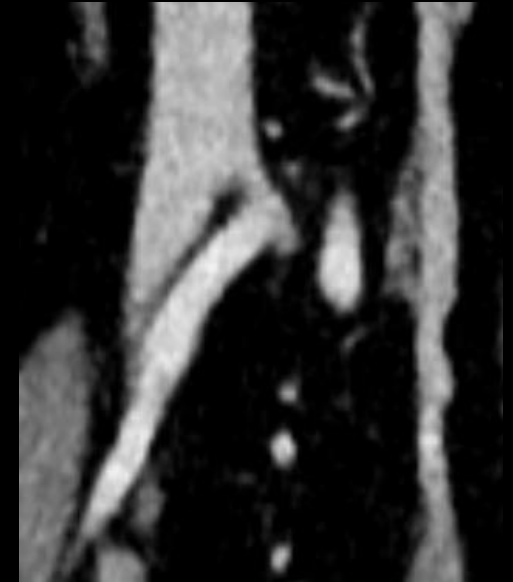

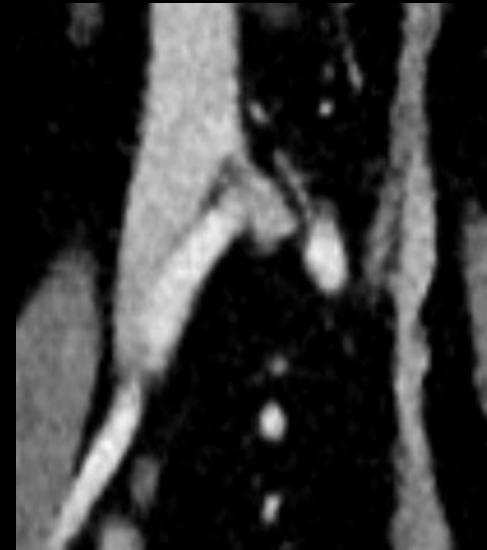

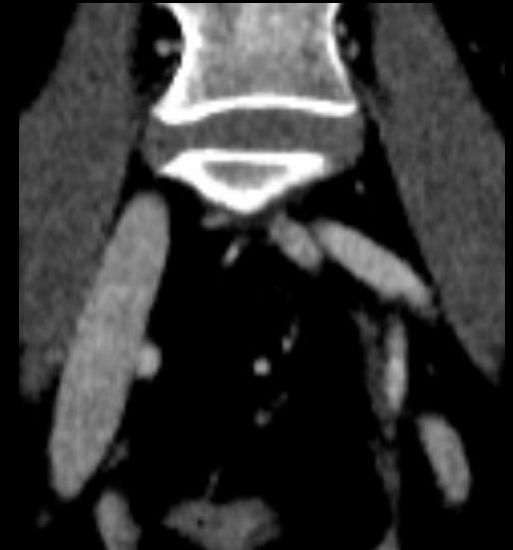

Angiografias – 25/07/25



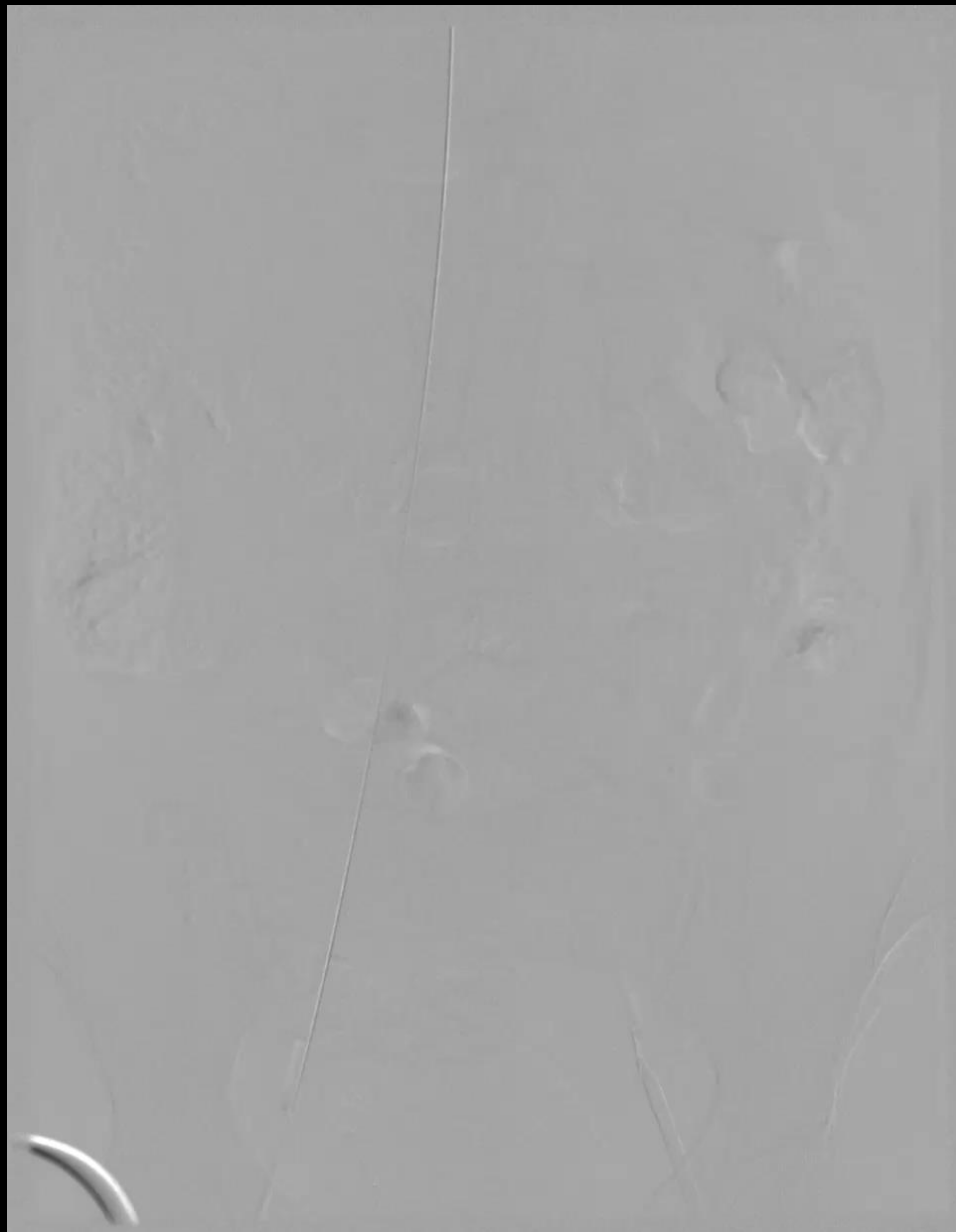

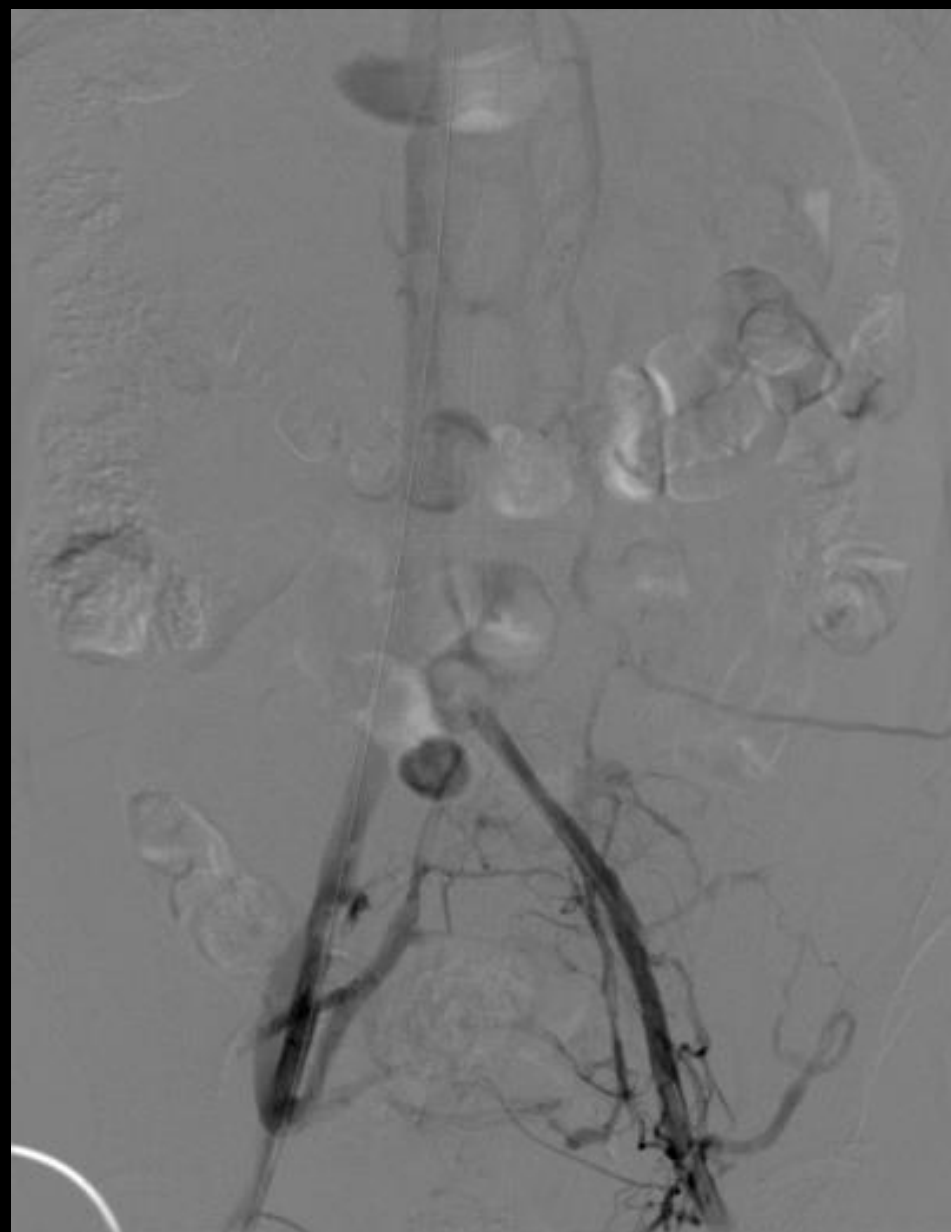

Angiografias – 25/07/25



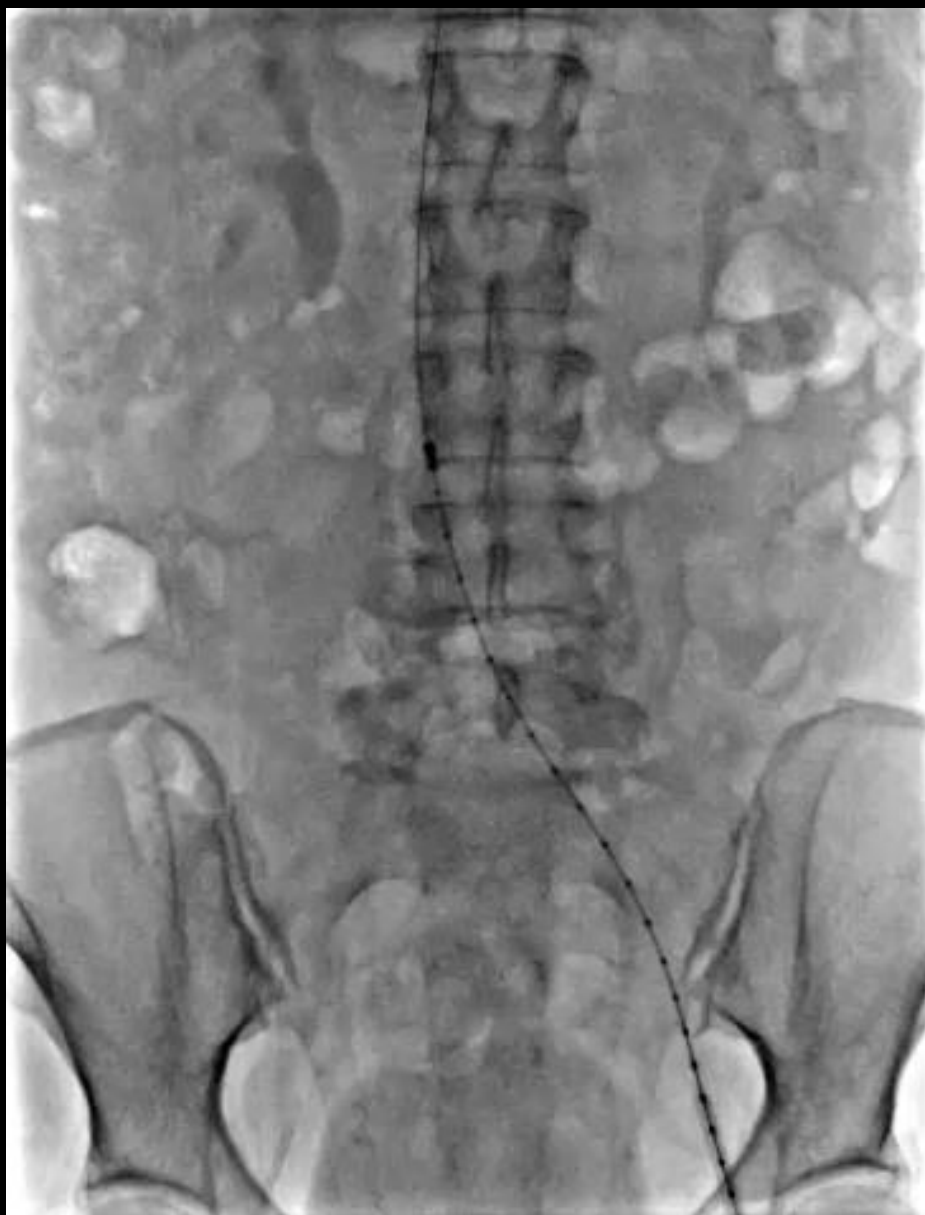

IVUS - Volcano



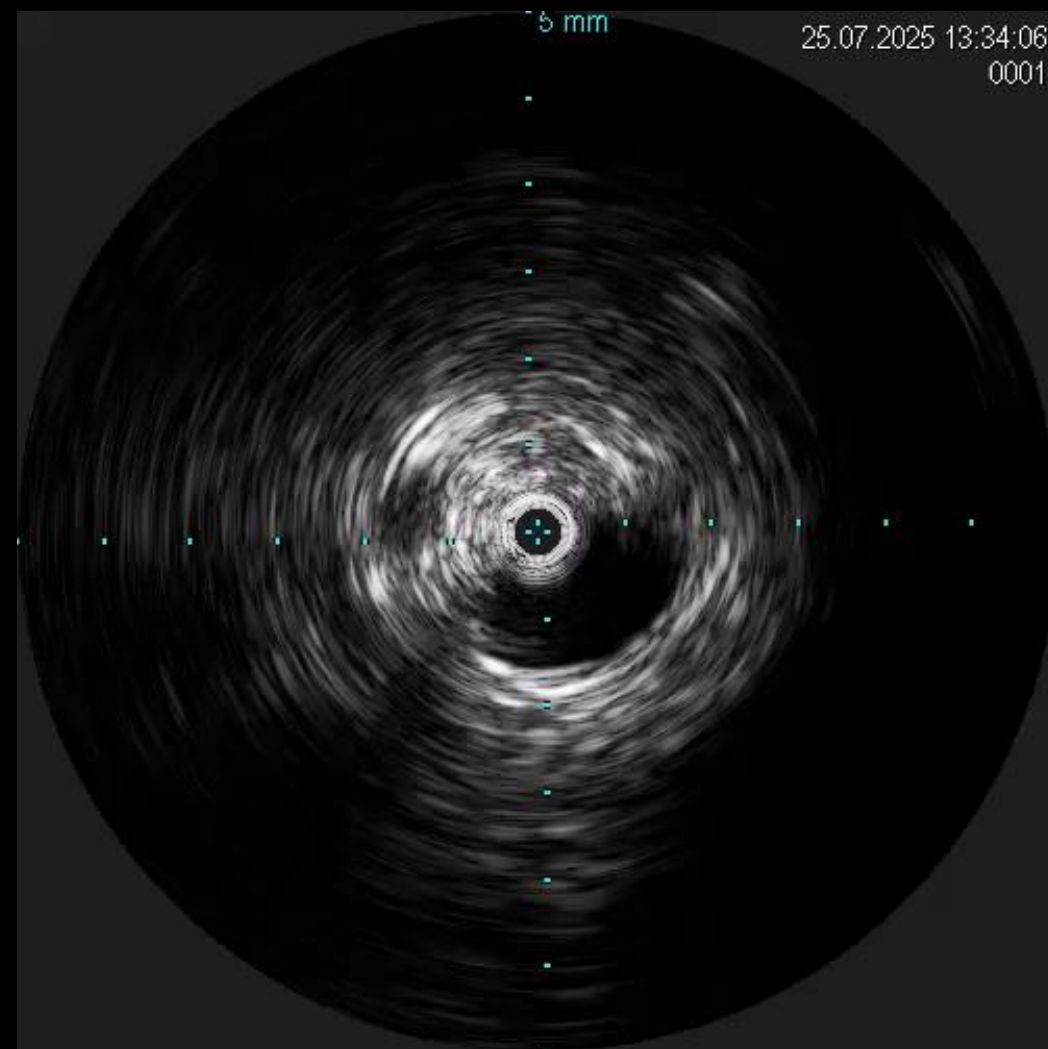

Angiografias – 25/07/25



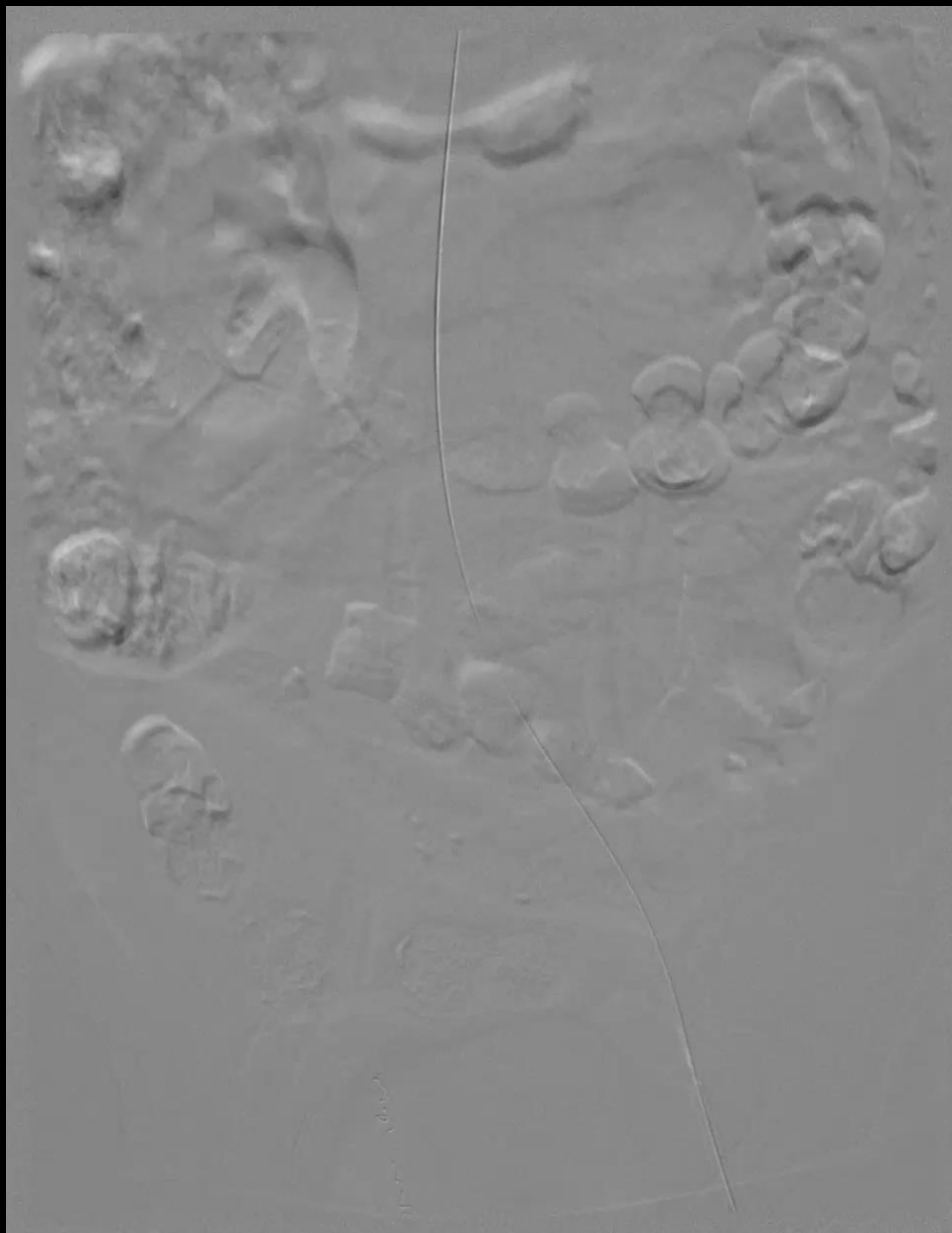

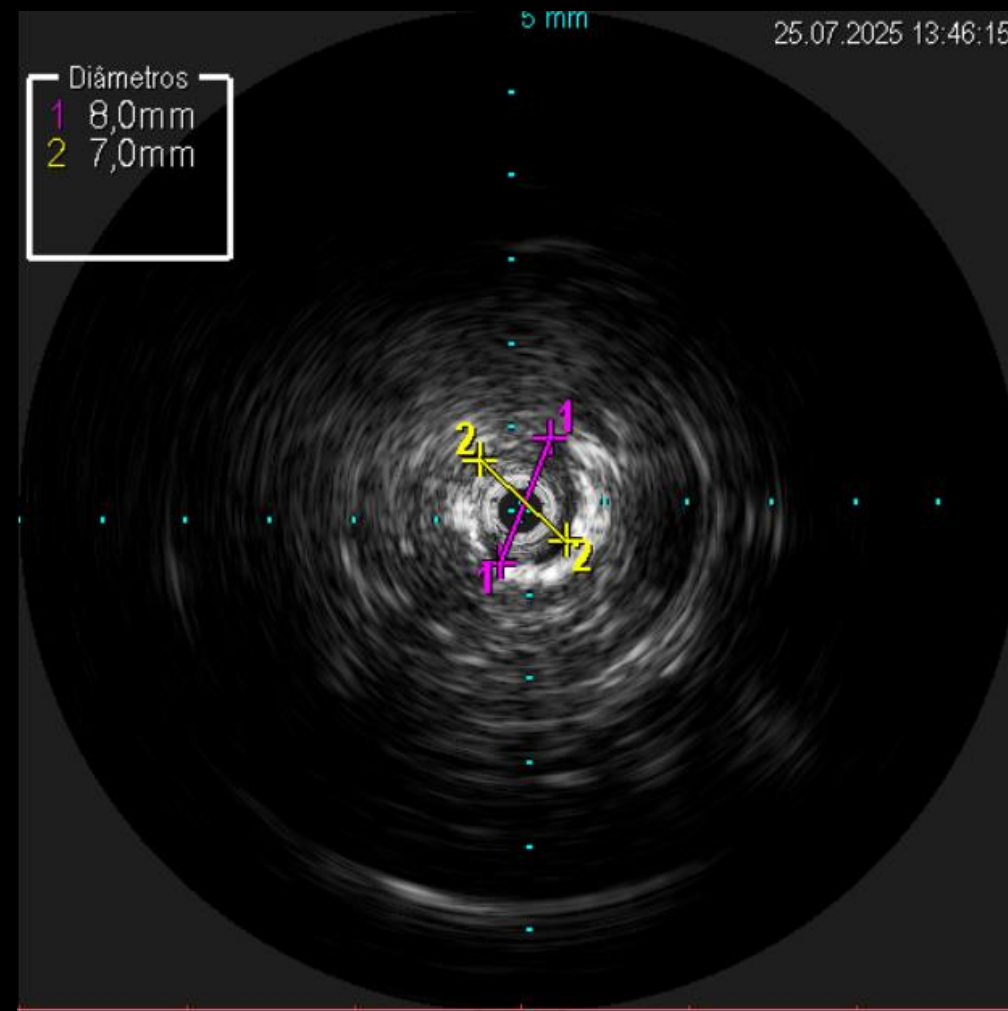

Angiografias – 25/07/25



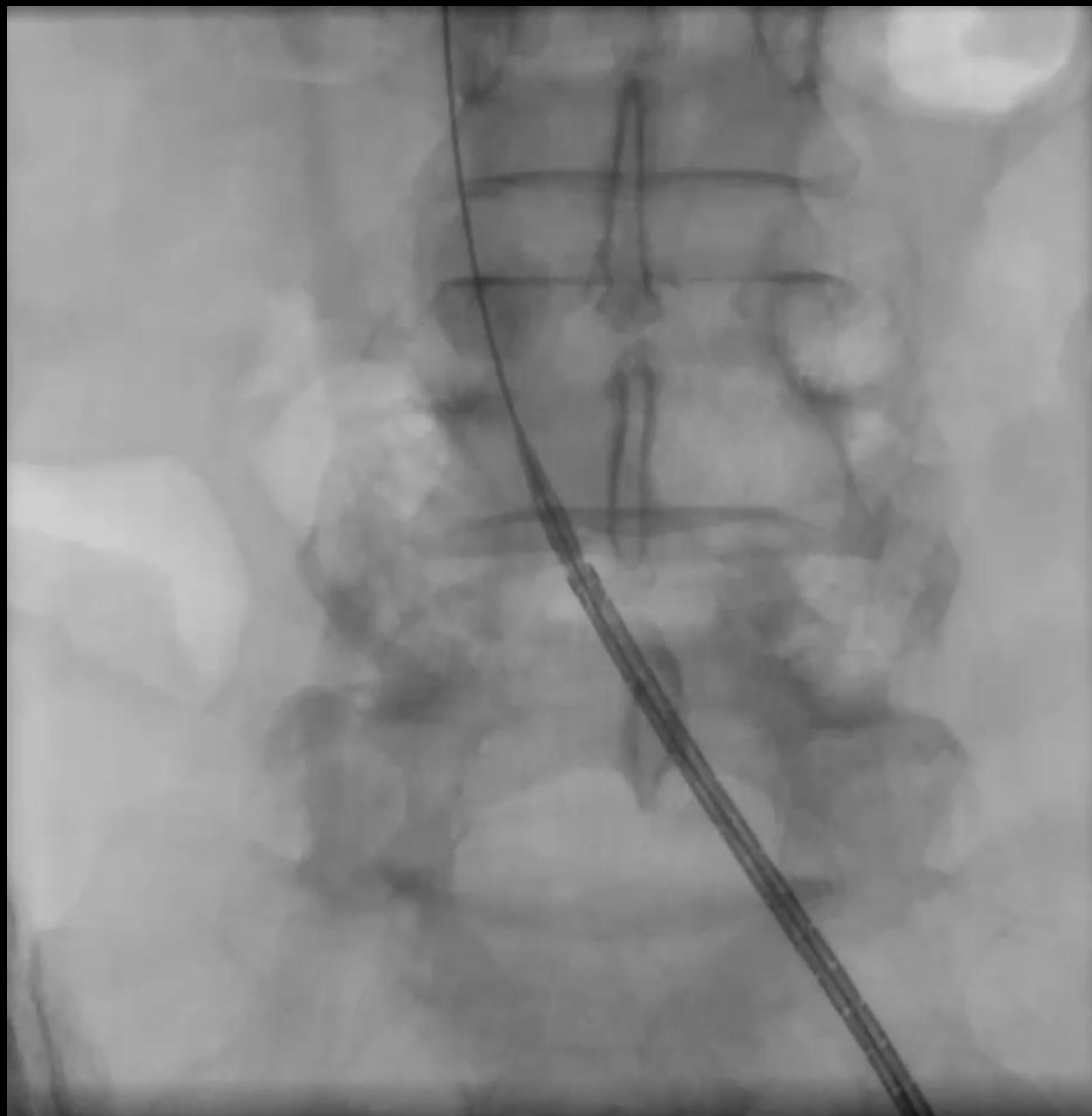

Stent Abre 12x100mm



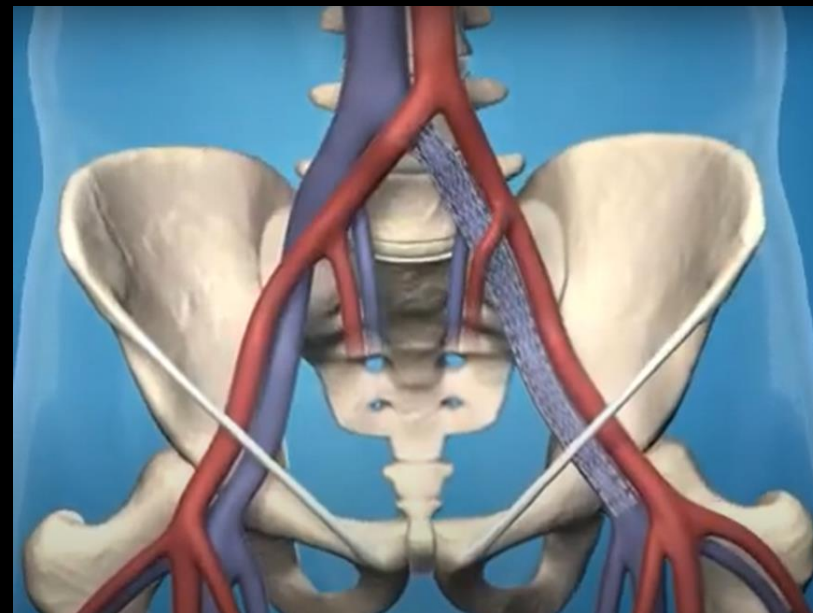

Angiografias – 25/07/25



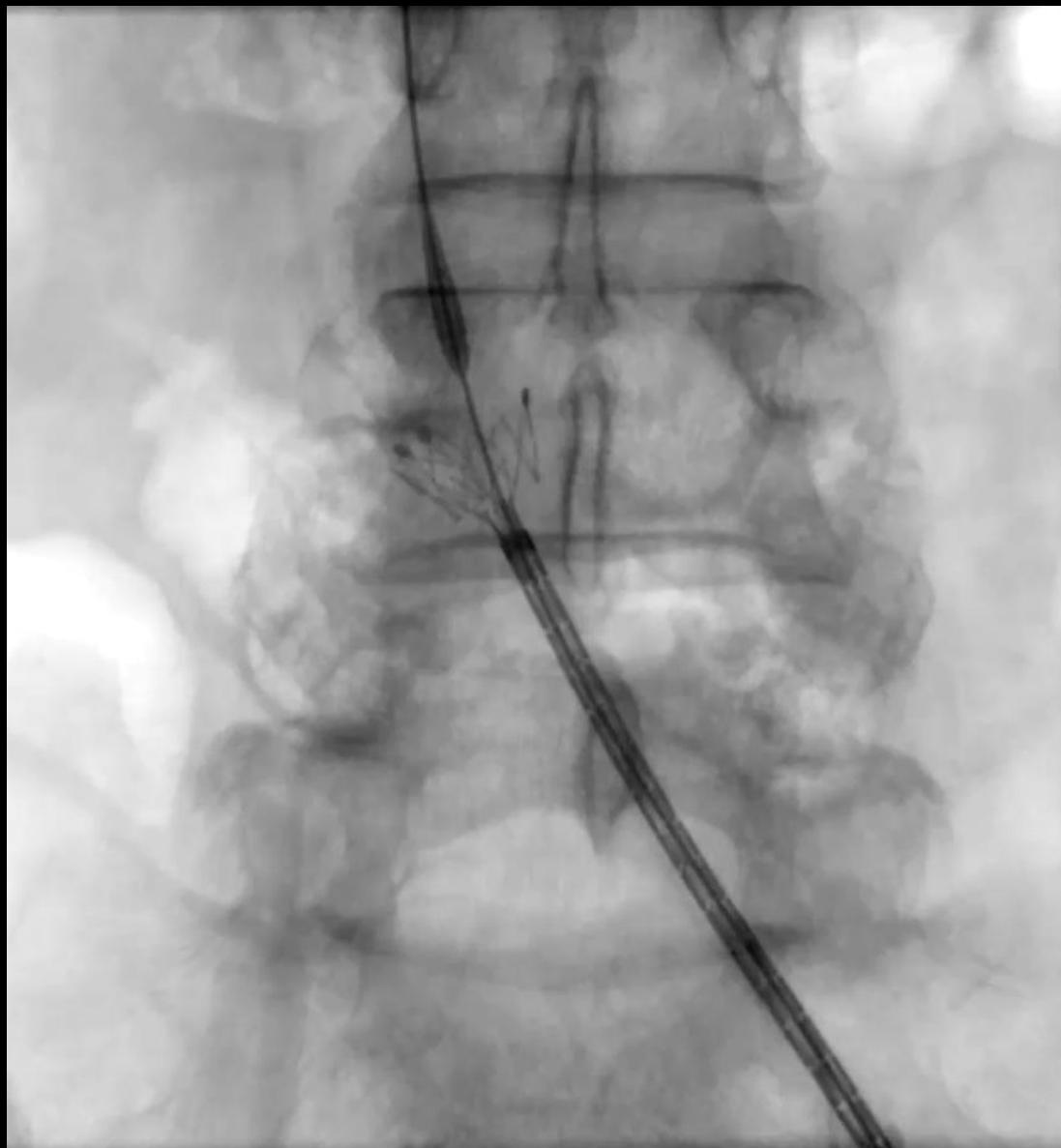

Stent Abre 12x100mm

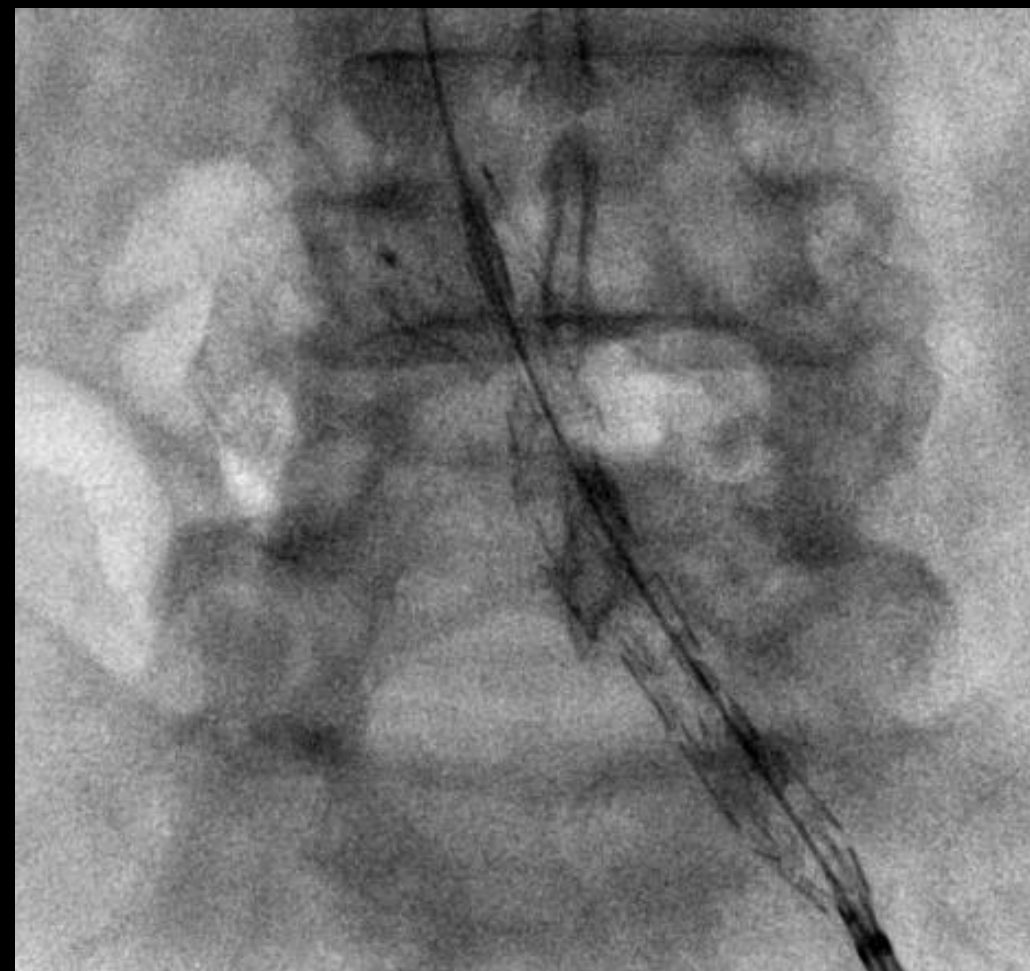

Angiografias – 25/07/25



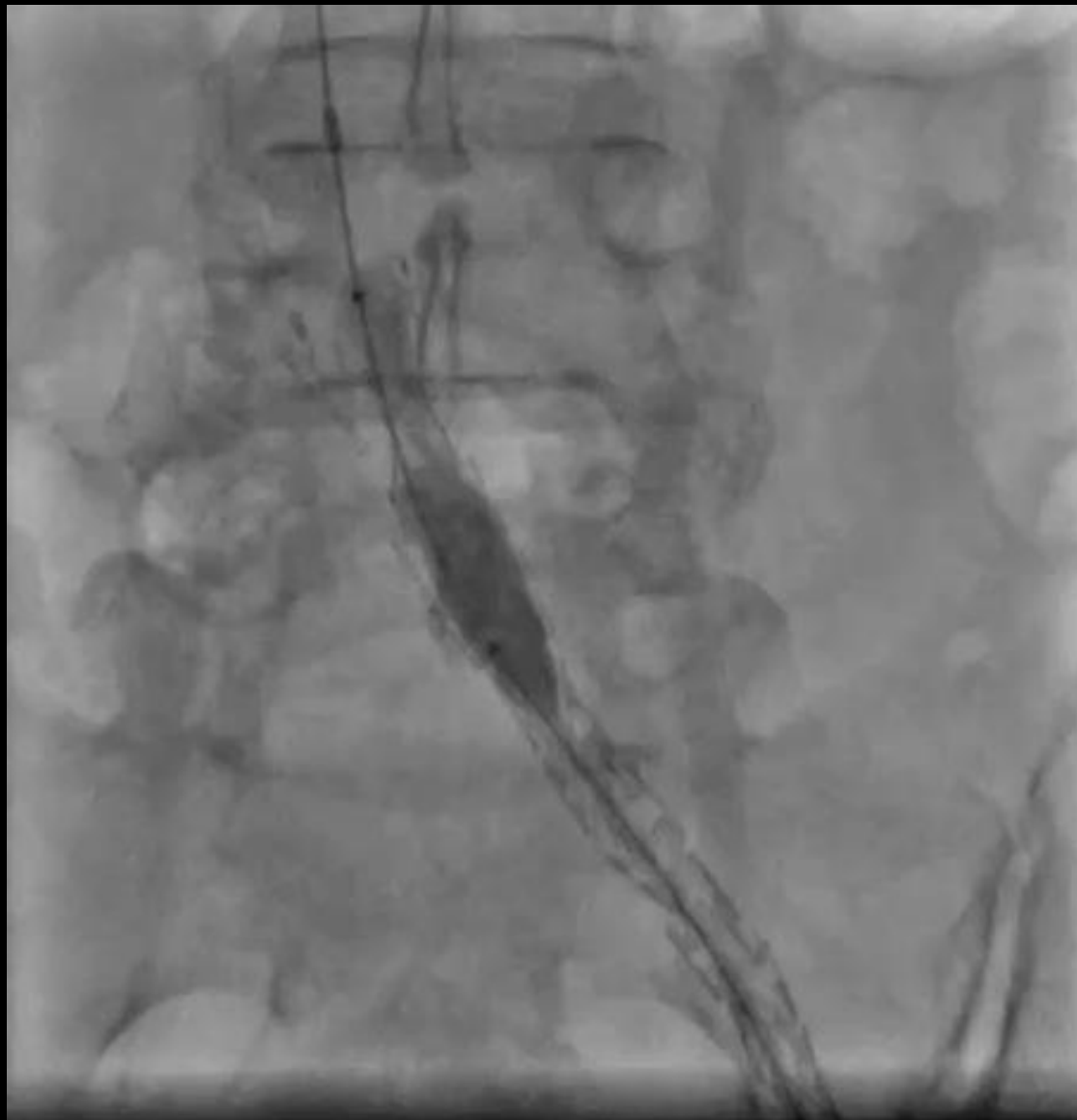

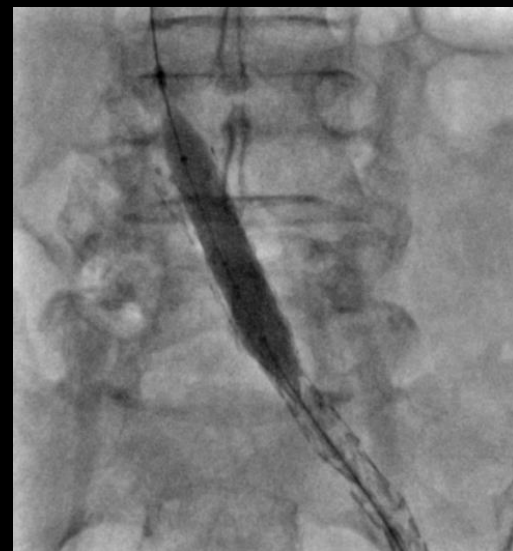

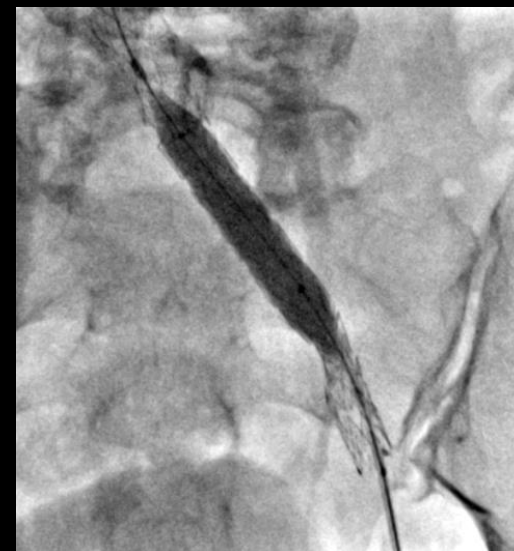

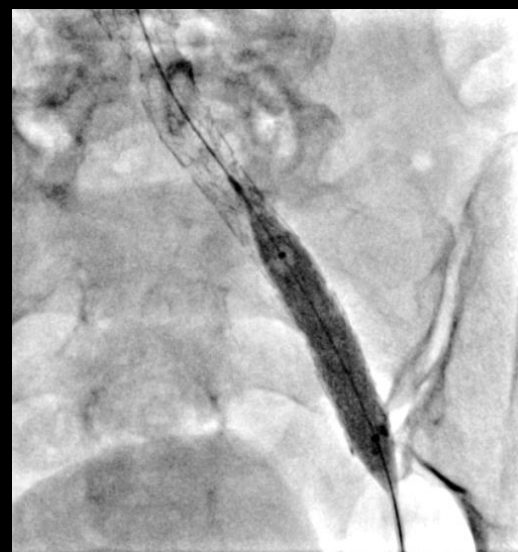

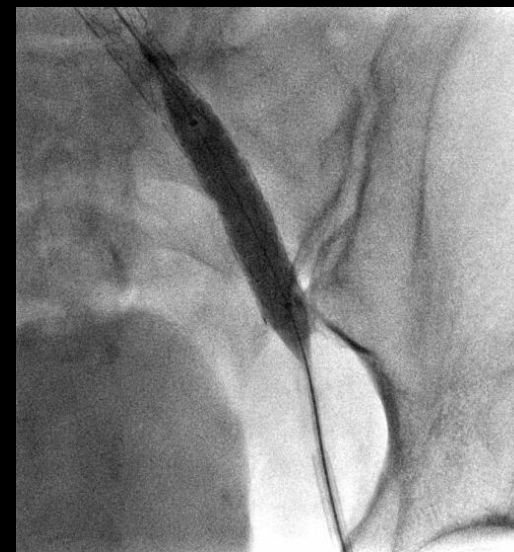

Balão Conquest 9x40mm

Angiografias – 25/07/25



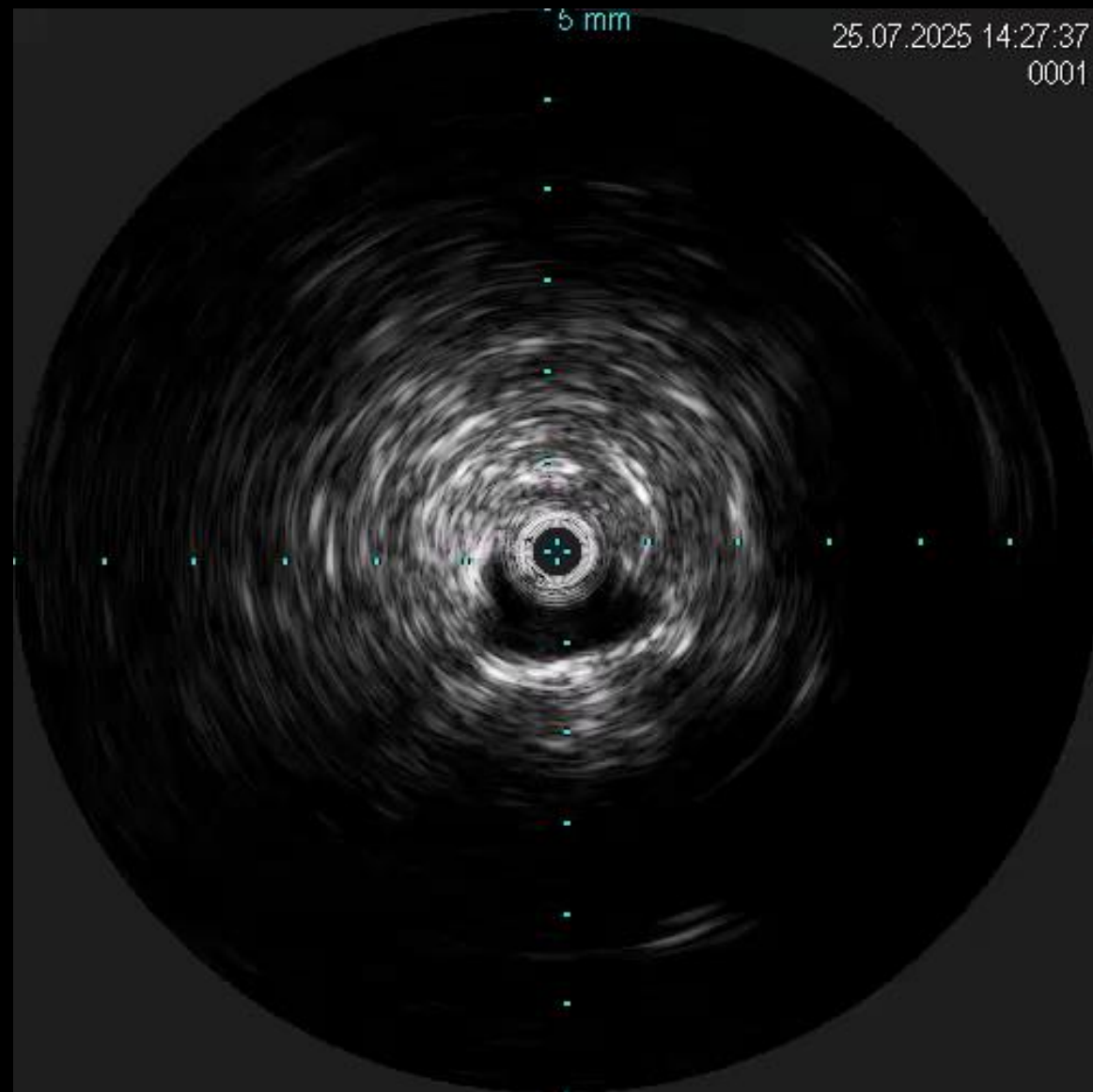

EVOLUÇÃO CLÍNICA:

(26/07/25) Paciente em BEG, eupneico em ar ambiente, sem queixas, nega dor, recebe alta hospitalar para acompanhamento ambulatorial com rivaroxabana 20mg/dia e AAS100mg/dia

Procedimento realizado: Tratamento da síndrome de Cockett com ATP de VICE com Stent Abre

EQUIPE

- Staffs: Dr. Marco Rivera
- R2: Danilo Brandão

MATERIAIS:

INTRODUTOR CATETER FIO GUIA	Introdutores 5F e 9F Hidrofílico 0,035"x260cm cateter vertebral 5F kit Site Rite
ESPECIAL	Cateter Volcano Visions PV 0,035 Stent Abre 12x100mm Balão Conquest 9x40mm
	Indeflator + seringa de bomba + 02 extensores de bomba